

Lymphoreticular system pathology

lecture 3
Dr. Ayser Hameed

Non-Hodgkin lymphoma-Clinical features

- ▶ Two thirds of NHLs and (virtually all Hodgkin lymphomas) present as **enlarged nontender lymph nodes** (often > 2 cm). The remaining one third of NHLs present with symptoms related to the **involvement of extranodal sites** (e.g., skin, stomach, or brain).
- ▶ The lymphocytic leukemias most often come to attention because of signs and symptoms related to the **suppression of normal hematopoiesis** by tumor cells in the bone marrow
- ▶ Symptoms related to **proteins secreted** from the tumor cells or from immune cells that are responding to the tumor → **Less likely than Hodgkin lymphoma to have B symptoms (only 20% versus 40% in Hodgkin lymphoma)**
- ▶ Lymphoid neoplasms often **disrupt normal immune function**. Both immunodeficiency and autoimmunity may be seen.

Risk factors and etiology in the development of NHLs

- ▶ The etiology of the majority of cases of non-Hodgkin lymphomas (NHL) is unknown.
- 1. **infectious agents** are an important cause in particular subtypes, see next table.
- 2. **immunodeficiency** (primary or secondary).
- 3. **autoimmune disorders** (Sjogren, rheumatoid arthritis, Hashimoto thyroiditis).
- 4. **Radiation.**
- 5. **Chemotherapy.**

Table of Infections associated with haemopoietic malignancies

Infection	Organism	Tumour
Virus	HTLV-1	Adult T-cell leukaemia/lymphoma
	Epstein-Barr virus	Burkitt and Hodgkin lymphomas; post-transplant lymphoproliferative disease (PTLD)
	HHV-8	Primary effusion lymphoma
	HIV-1	High-grade B-cell lymphoma, primary CNS lymphoma, Hodgkin lymphoma
	Hepatitis C	Marginal zone lymphoma
Bacteria	Helicobacter pylori	Gastric lymphoma (mucosa-associated lymphoid tissue MALT)
Protozoa	Malaria	Burkitt lymphoma

The WHO Classification of lymphoid neoplasms

- ▶ The World Health Organization (WHO) classification of lymphoid neoplasms considers the **morphology, cell of origin** (determined by immunophenotyping i.e. the study of surface molecules exhibited by tumor cells like CD3 for T-cells and CD20 for B-cells...etc), **clinical features**, and **genotype** (e.g., karyotype, presence of viral genomes) of each entity.

Table 12.7 WHO Classification of Lymphoid Neoplasms^a

Precursor B Cell Neoplasms
<i>Precursor B cell leukemia/lymphoma (B-ALL)</i>
Peripheral B Cell Neoplasms
<i>B cell chronic lymphocytic leukemia (CLL)/small lymphocytic lymphoma (SLL)</i> B cell prolymphocytic leukemia Lymphoplasmacytic lymphoma <i>Mantle cell lymphoma</i> Follicular lymphoma Extranodal marginal zone lymphoma Splenic and nodal marginal zone lymphoma Hairy cell leukemia Plasmacytoma/plasma cell myeloma Diffuse large B cell lymphoma (multiple subtypes) Burkitt lymphoma
Precursor T Cell Neoplasms
<i>Precursor T cell leukemia/lymphoma (T-ALL)</i>
Peripheral T/NK Cell Neoplasms
T cell prolymphocytic leukemia T cell granular lymphocytic leukemia <i>Mycosis fungoides/Sézary syndrome</i> <i>Peripheral T cell lymphoma, unspecified</i> Angioimmunoblastic T cell lymphoma Anaplastic large cell lymphoma Enteropathy-type T cell lymphoma Panniculitis-like T cell lymphoma Hepatosplenic $\gamma\delta$ T cell lymphoma Adult T cell lymphoma/leukemia Extranodal NK/T cell lymphoma Aggressive NK cell leukemia
Hodgkin Lymphoma
<i>Nodular sclerosis</i> <i>Mixed cellularity</i> Lymphocyte-rich Lymphocyte-depleted Lymphocyte predominant

NK, Natural killer; WHO, World Health Organization.

^aEntries in italics are among the most common lymphoid tumors.

Investigations

1. Histology

- ▶ **Lymph node biopsy** or other involved tissue is the definitive investigation.

Morphological examination is assisted by Immunophenotypic and genetic analysis.

- ▶ **A fine needle aspiration**

(aspirating cells from enlarged lymph node using syringe) may be performed to exclude another cause of lymphadenopathy (e.g.tuberculosis, carcinoma) but less useful in establishing a diagnosis of lymphoma.

2. Hematological investigations: -

- ▶ In advanced disease with marrow involvement, there may be anemia, neutropenia or thrombocytopenia.
- ▶ Blood film: of paramount importance in the leukemias and if lymphoma cells spill out to the circulation.
- ▶ Trephine biopsy of marrow to see if there is bone marrow involvement.

3. Biochemical tests: Increase LDH and uric acid.

4. Immunological tests: immunoglobulin electrophoresis may reveal a paraprotein.(immunoglobulin secreted by neoplastic plasma cells).

Specific subtypes of non-Hodgkin's lymphoma:

1. Follicular lymphoma: 40% of adult lymphomas. It is often characterized by a benign course for many years.

It is associated with the **t(14,18)** translocation (fuses the *BCL2* gene to the IgH locus on chromosome 14 and leads to the inappropriate expression of BCL2 protein, which functions to prevent apoptosis).

- ▶ Follicular lymphoma occurs predominantly in **older persons** (rarely before age 20 years) and affects males and females equally.
- ▶ The natural history is **prolonged** (median survival, 7-9 years), but follicular lymphoma is not easily curable, a feature that is common to most of the **indolent lymphoid malignancies and eventually could transform into more aggressive type.**



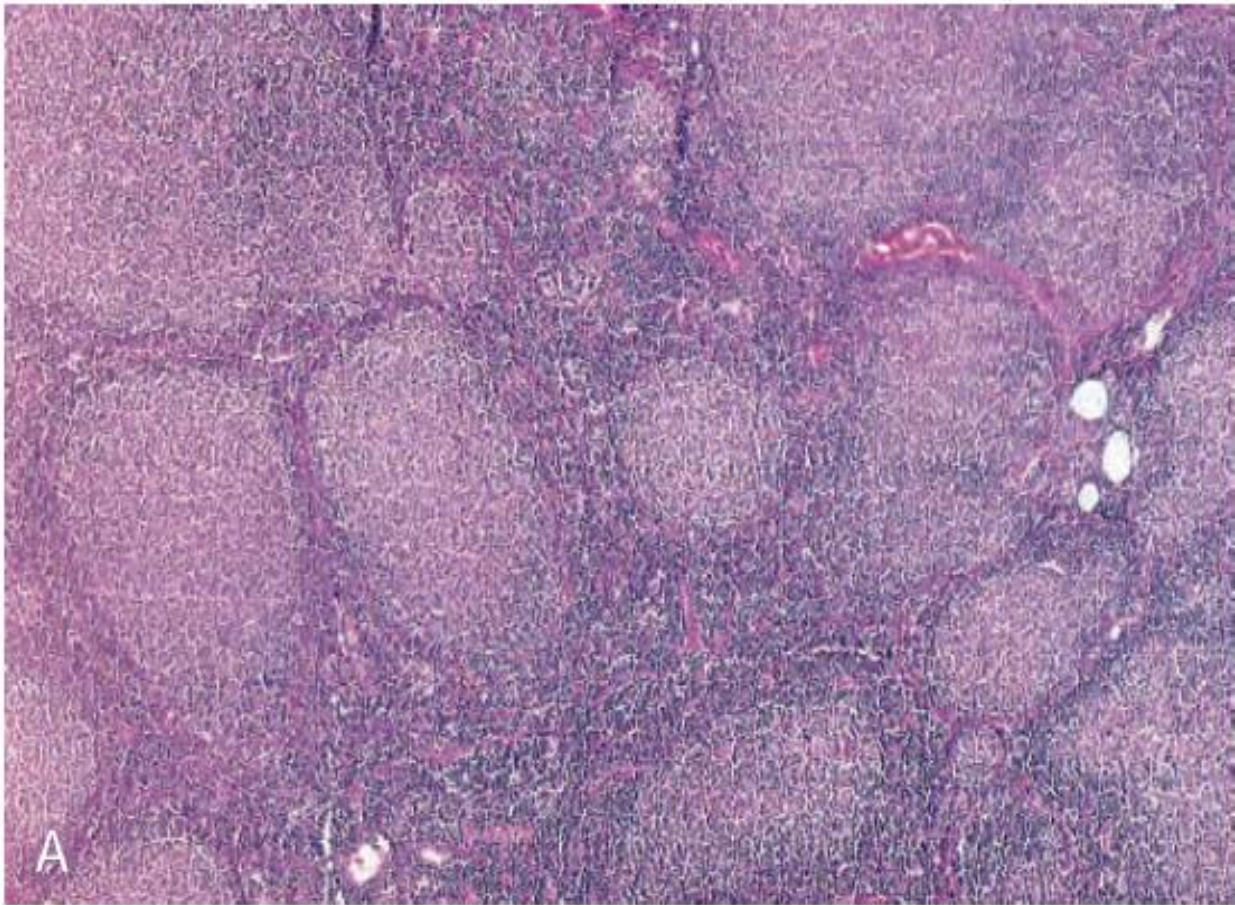

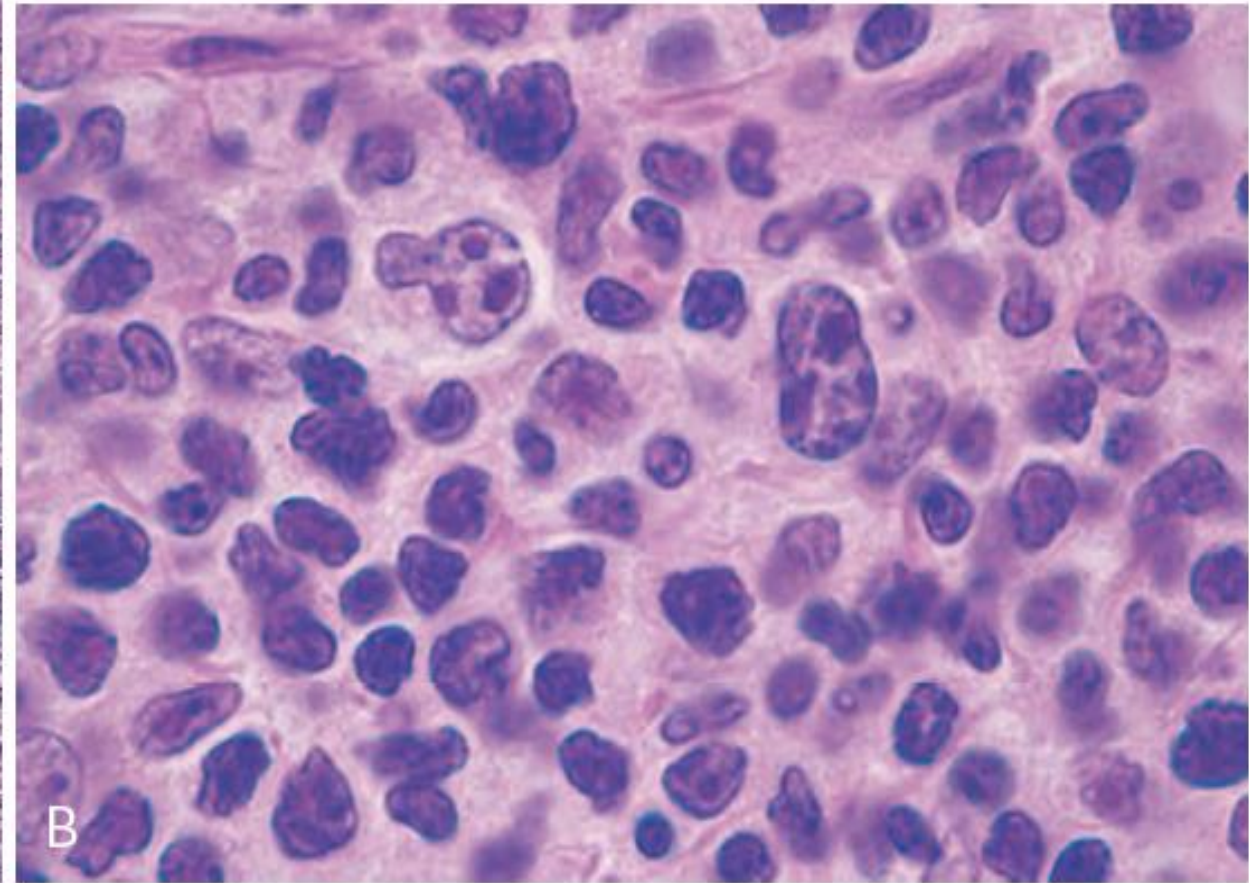

A: follicular lymphoma with follicles like aggregates of tumor cells.

B: mixtures of small and large tumor cells originating from germinal centers.

2. Mantle cell lymphoma

- ▶ 6% of adult lymphomas , B-cell origin.
- ▶ Small to intermediate-sized cells resembling/originating from mantle zone.
- ▶ diffuse growth pattern.
- ▶ associated with a t(11,14) translocation that results in over-expression of **cyclin D₁**.
- ▶ moderately aggressive.

3. Marginal zone lymphomas: nodal or extranodal

- ▶ This **indolent** B cell tumor arises most commonly in epithelial tissues such as the stomach, salivary glands, small and large bowel, lungs, orbit, and breast. (MALT lymphomas is a form of extranodal marginal zone lymphoma).
- ▶ ~5% of adult lymphomas.
- ▶ Associated with chronic inflammation like autoimmune disease as in thyroiditis or stomach in association with *H. pylori* gastritis).

4. Diffuse Large B-Cell Lymphoma:

- ▶ It is the most common type of NHL lymphoma.
- ▶ Heterogeneous group of mature B cell tumors that share a similar large-cell morphology and aggressive clinical behavior.
- ▶ Highly associated with rearrangements or mutations of *BCL6* gene or BCL2.

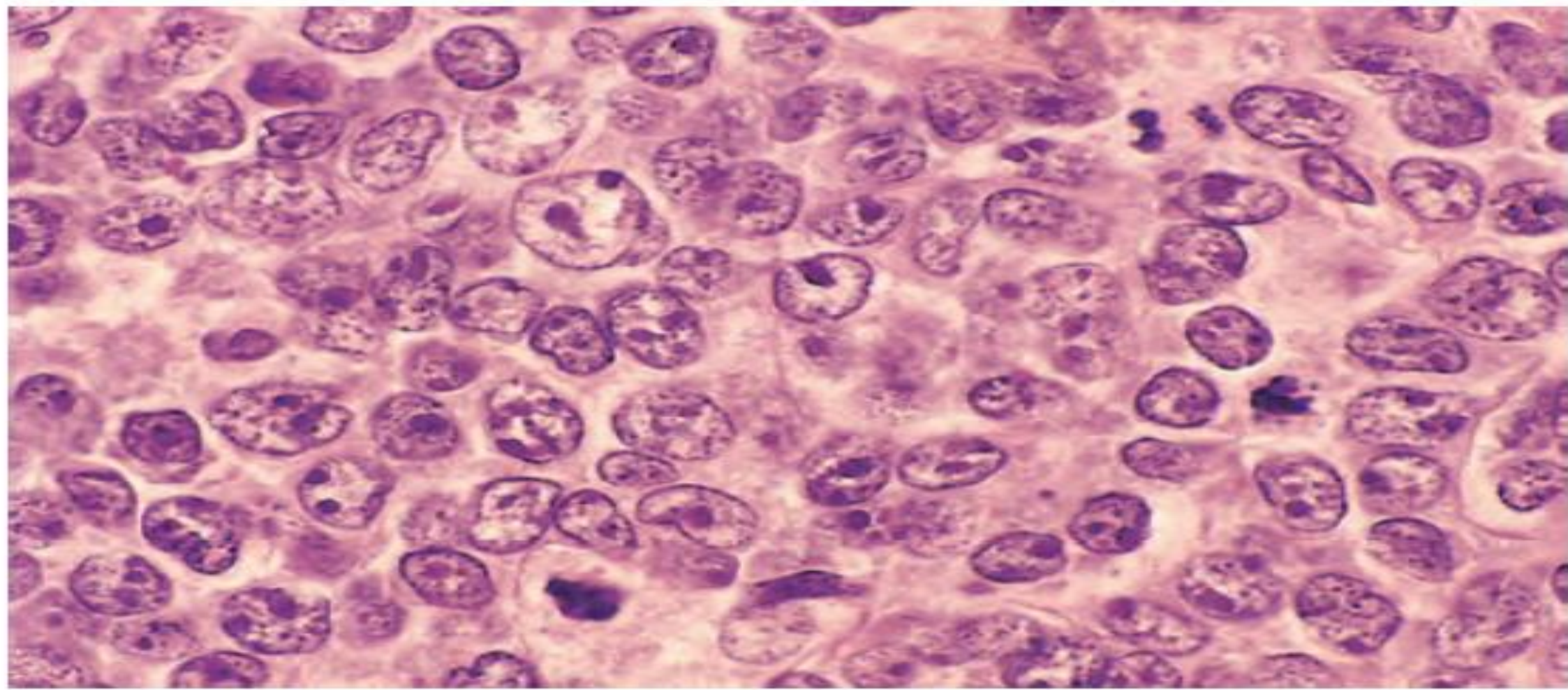

Figure 13-13 Diffuse large B-cell lymphoma. Tumor cells have large nuclei, open chromatin, and prominent nucleoli. (Courtesy Dr. Robert W. McKenna, Department of Pathology, University of Texas Southwestern Medical School, Dallas, Texas.)

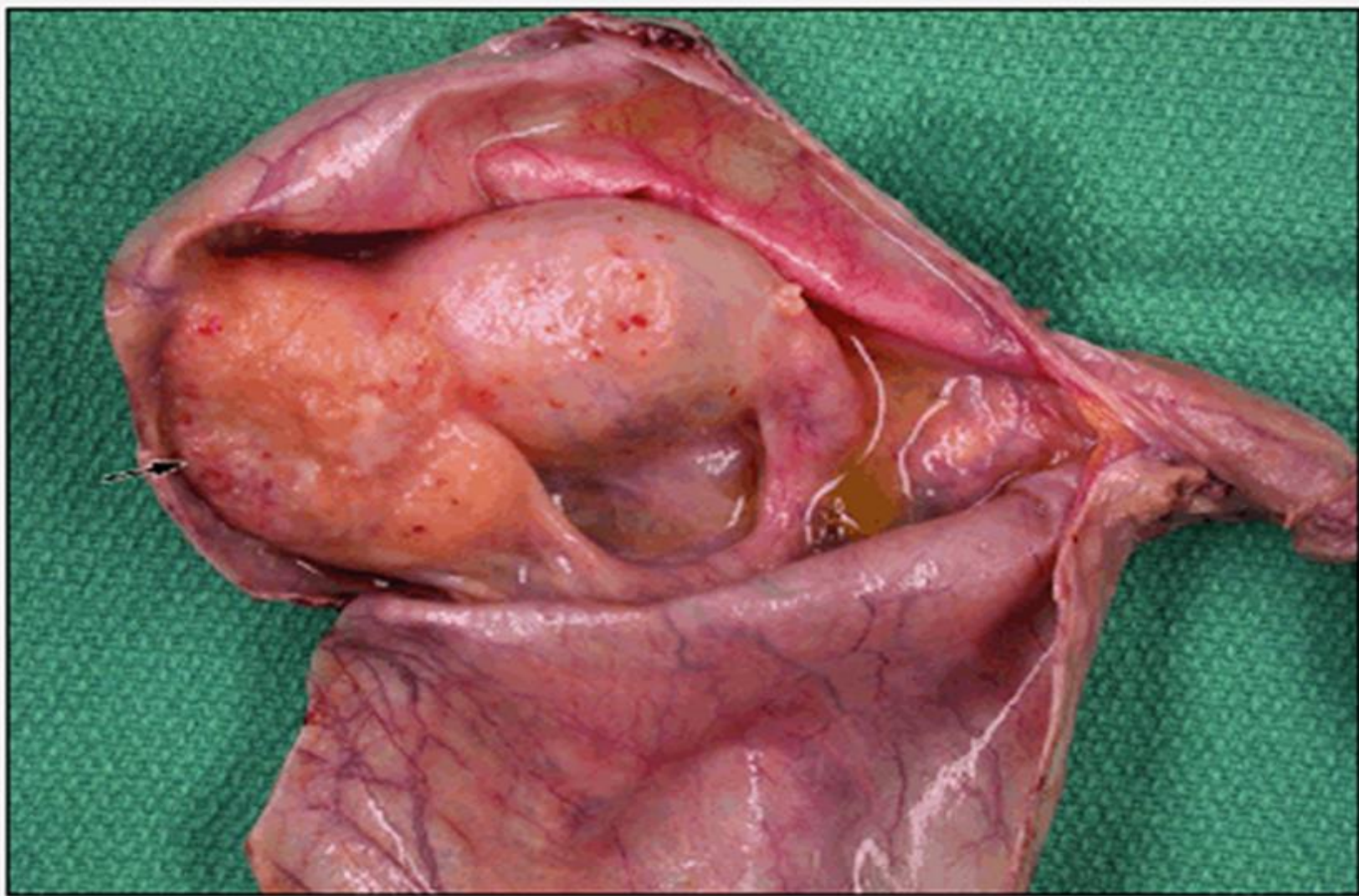

Figure 5.90 Diffuse large B-cell lymphoma involving the inferior aspect of a testis.

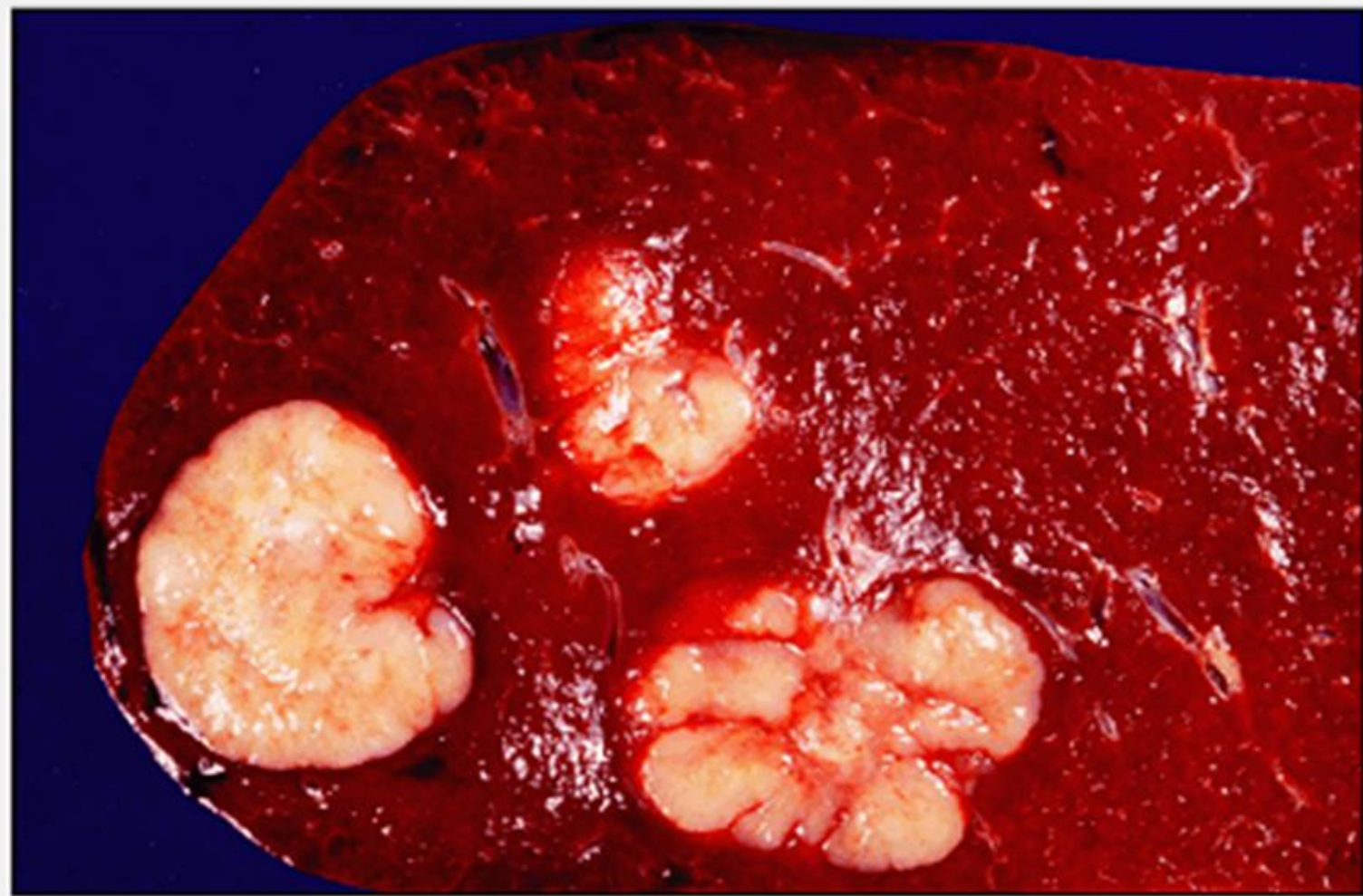

Figure 5.96 Diffuse large B-cell lymphoma involving spleen. Multiple large discrete tumors are visible in this gross splenectomy specimen.

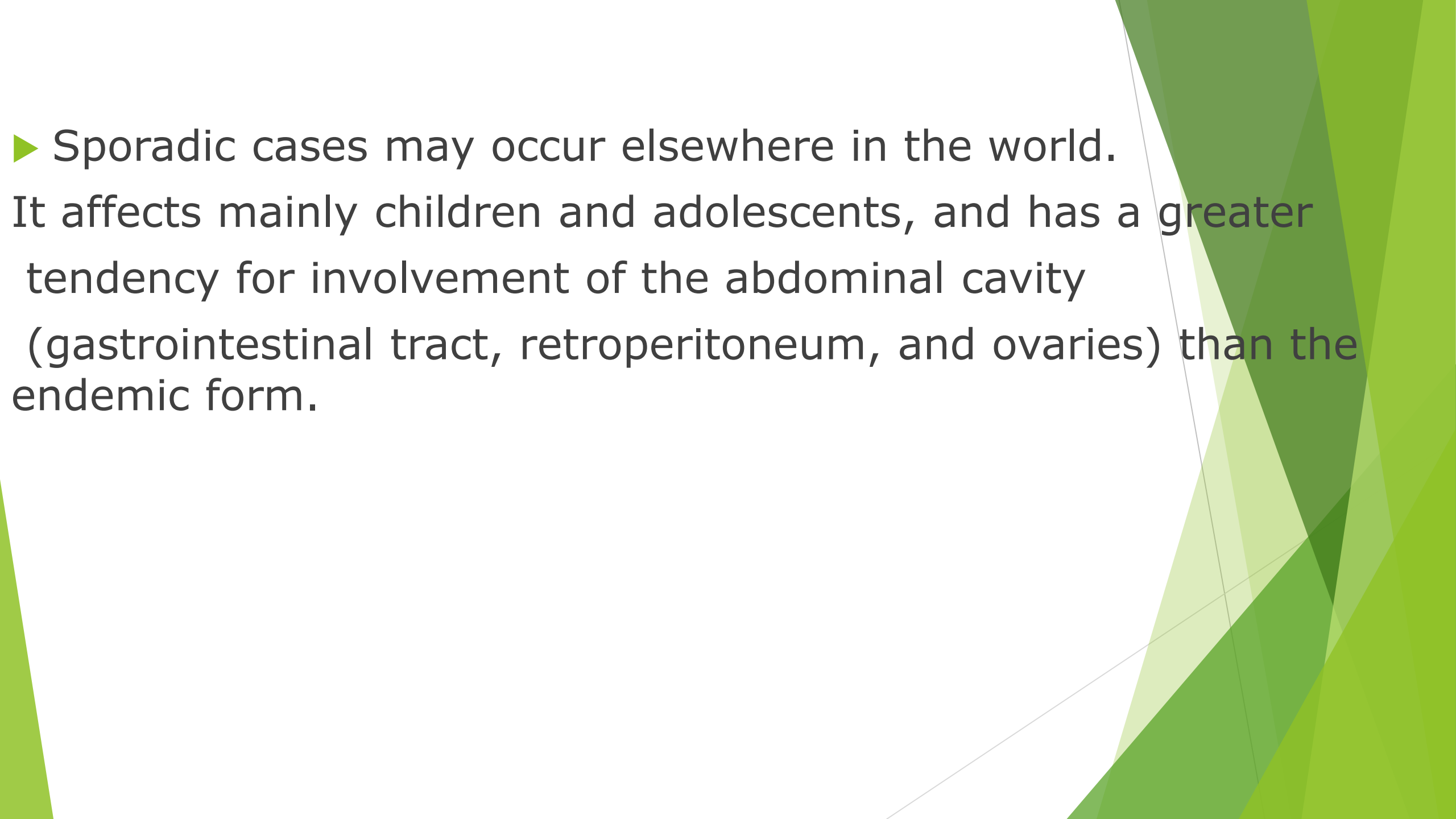
5. Burkitt's lymphoma: is one of the most highly proliferative subtypes of any tumors. It is associated with ***translocations of the c-MYC gene on chromosome 8, as result of translocation (t(8;14)).***

► Endemic (African) Burkitt's lymphoma is seen in areas with chronic malaria exposure and is associated with Epstein-Barr virus (EBV) infection.

Typically, the patient, usually a child, presents with massive lymphadenopathy of the jaw which is initially very responsive to chemotherapy although long-term cure is uncommon.



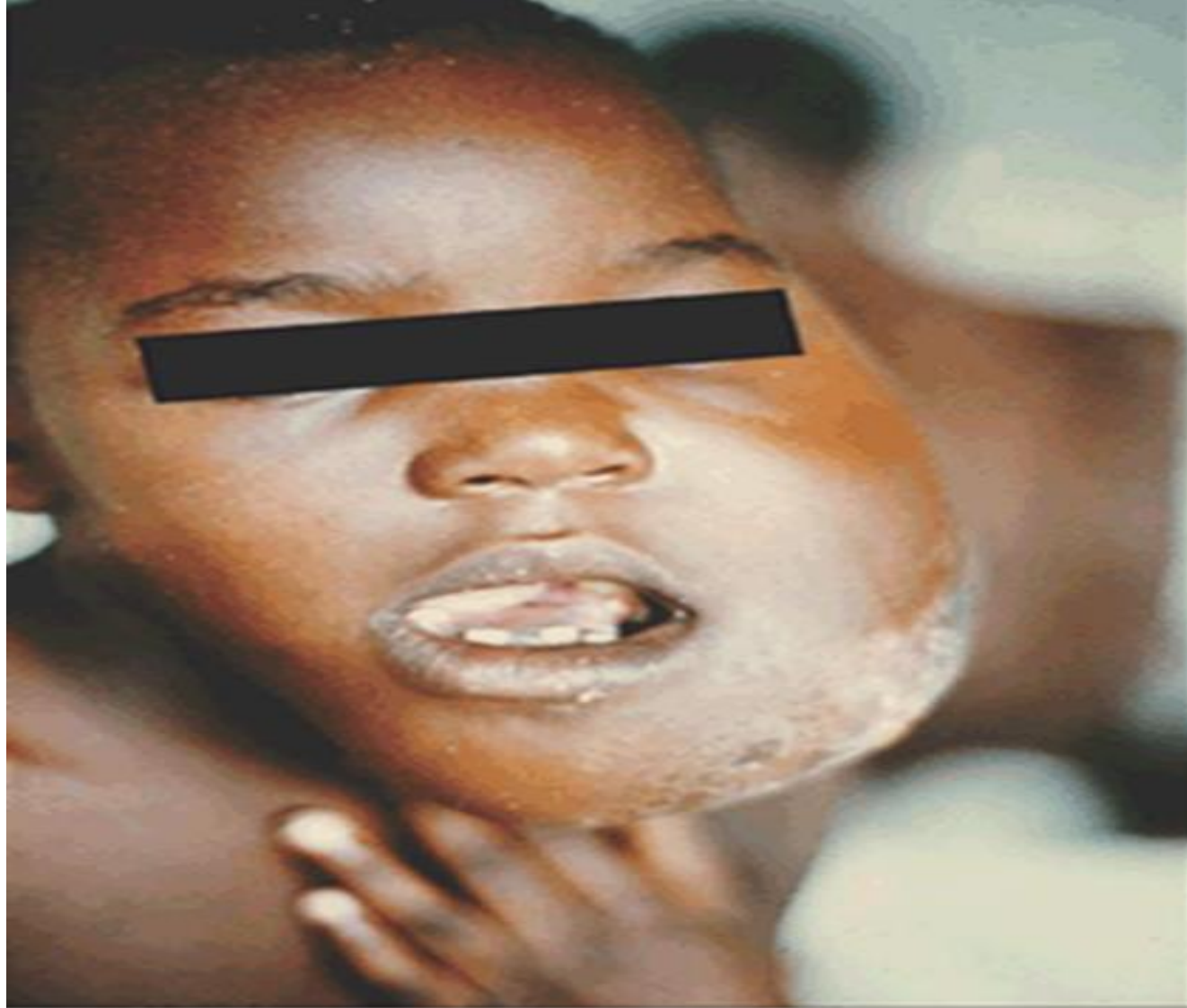

**Endemic (African) Burkitt's
lymphoma**



► Sporadic cases may occur elsewhere in the world. It affects mainly children and adolescents, and has a greater tendency for involvement of the abdominal cavity (gastrointestinal tract, retroperitoneum, and ovaries) than the endemic form.

Clinical Staging of Hodgkin and Non-Hodgkin Lymphomas (Ann Arbor staging)*

Stage I	Involvement of a single lymph node region (I) or involvement of a single extralymphatic organ or tissue (I _E)
Stage II	Involvement of two or more lymph node regions on the same side of the diaphragm alone (II) or with involvement of limited contiguous extralymphatic organs or tissue (II _E)
Stage III	Involvement of lymph node regions on both sides of the diaphragm (III), which may include the spleen (III _S), limited contiguous extralymphatic organ or site (III _E), or both (III _{ES})
Stage IV	Multiple or disseminated foci of involvement of one or more extralymphatic organs or tissues with or without lymphatic involvement

***All stages are further divided on the basis of the absence (A) or presence (B) of the following systemic symptoms: significant fever, night sweats, unexplained loss of more than 10% of normal body weight.**

Disorders of the Spleen

- ▶ The spleen is frequently involved in a wide variety of systemic diseases.
- ▶ In virtually all instances the spleen responds by enlarging (splenomegaly), an alteration that produces a set of stereotypical signs and symptoms.
- ▶ Evaluation of the extent of splenomegaly can give clues to causes:
 - 1. *Massive splenomegaly*** (weight > 1000 g):
 - ▶ Myeloproliferative neoplasms (CML).
 - ▶ certain indolent leukemias (CLL).
 - ▶ many lymphomas.
 - ▶ infectious diseases (e.g., malaria).

2. Moderate splenomegaly (weight 500–1000 g):

- Chronic congestive splenomegaly (portal hypertension);
- acute leukemia.
- Hemolytic anemias.

3. Mild splenomegaly (weight < 500 g):

- Acute splenitis.
- acute splenic congestion.
- Infectious mononucleosis.

Hypersplenism:

► *Hypersplenism* is a clinical syndrome that can be seen in any form of splenomegaly (it does not imply a specific causal mechanism).

It is characterized by:

1. Enlargement of the spleen.
2. Reduction of at least one cell line in the blood in the presence of normal bone marrow function(anaemia, leukopenia or thrombocytopenia which is the most common).
3. Evidence of increased release of premature cells, such as reticulocytes or immature platelets, from the bone marrow into the blood.

Hyposplenism:

- ▶ Patients with functional hyposplenism have impaired immunity to blood - borne bacterial and protozoal infections, and persistent thrombocytosis.

THANKS

The background features abstract, overlapping geometric shapes in various shades of green, ranging from light lime to dark forest green. These shapes are primarily located on the right side of the frame, creating a modern, layered effect against the white background.