

Preparation of mouth for R.P.D.

Mouth preparation includes 3 categories:

- 1- Oral surgical preparation
- 2- periodontal preparation
- 3- preparation of abutment teeth

Oral surgical Preparation

- 1- Extraction
- 2-Removal of residual roots
- 3- Impacted Teeth
- 4- Malposed teeth
- **5- Cysts And Odontogenic Tumors**
- 6- Exostosis And Tori
- 7- Hyperplastic Tissue
- 8-Muscle Attachment and Freni
- 9- Bony Spines And Knife_Edge Ridges
- 10- Polyps, Papillomas, And Traumatic Hemangiomas
- 11- Hyperkeratosis, Erythroplasia, And Ulcerations
- 12- Dentofacial Deformity
- **13- Osseointegrated Devices**
- 14- Augmentation Of Alveolar Bone

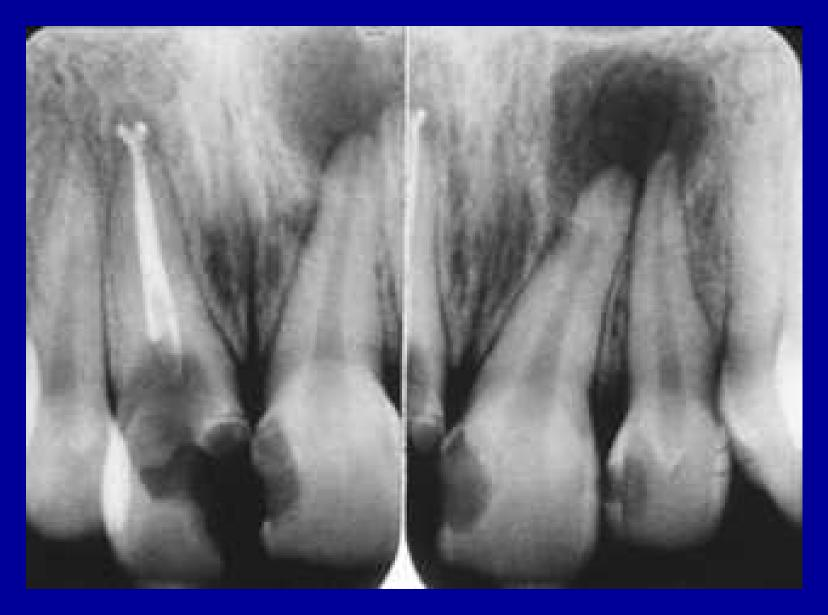

Periapical Lesion (Periapical Cyst)

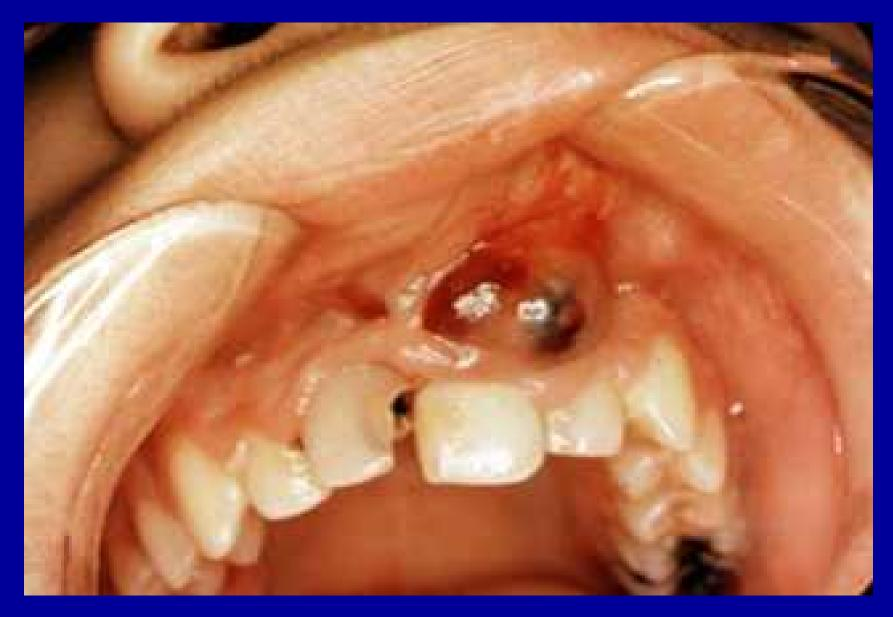

Periapical abscess

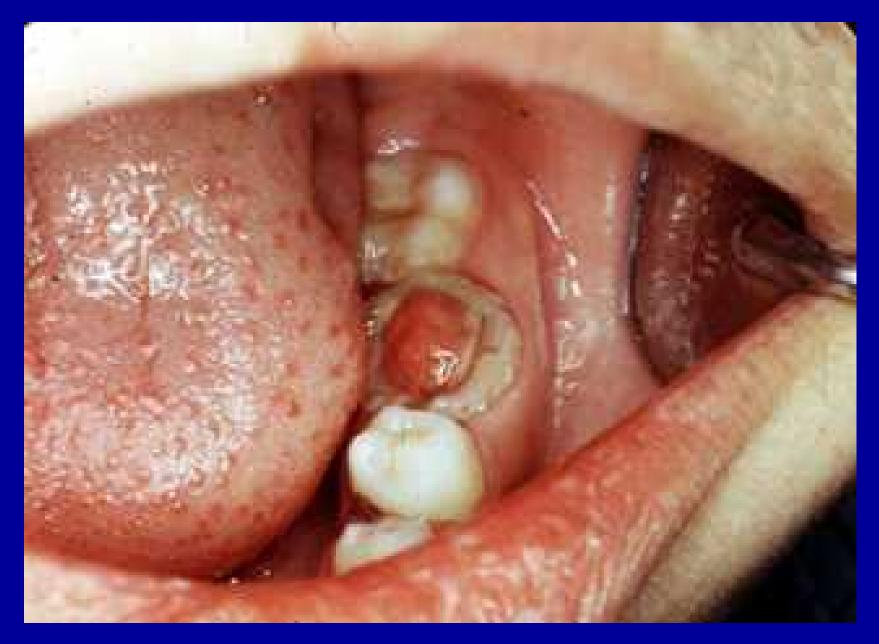

Chronic Hyperplastic Pulpitis (Pulp Polyp)

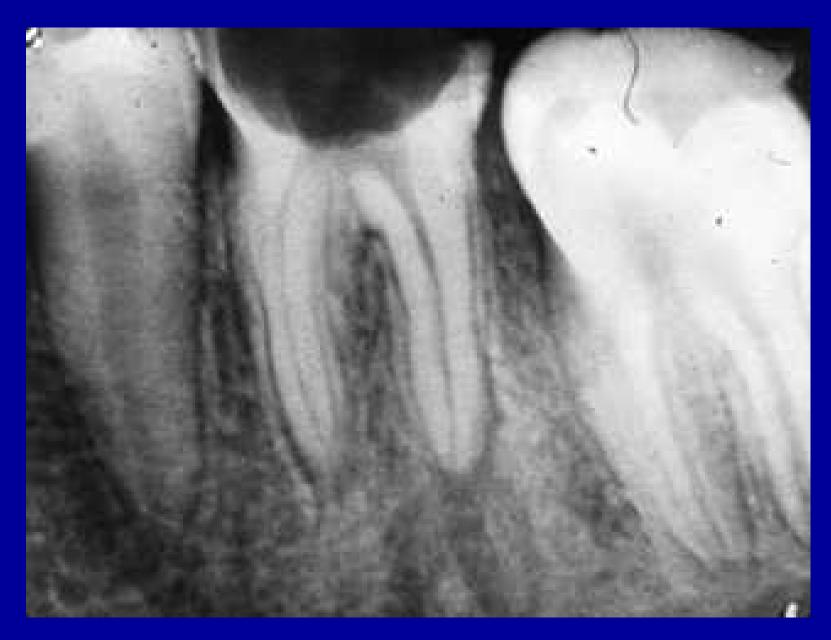

Pulp Disease

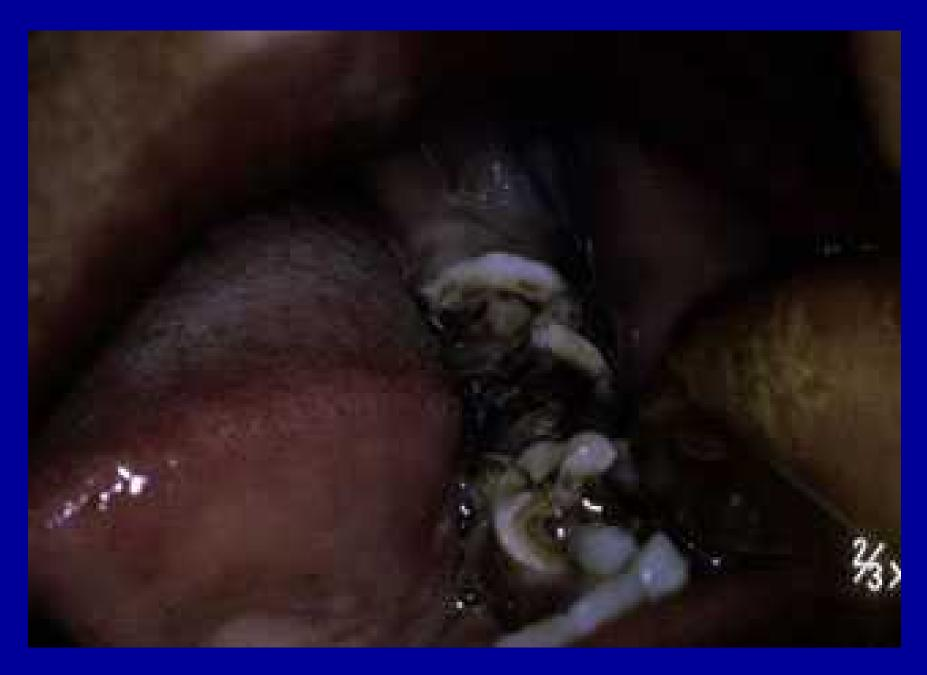

Rampant Caries

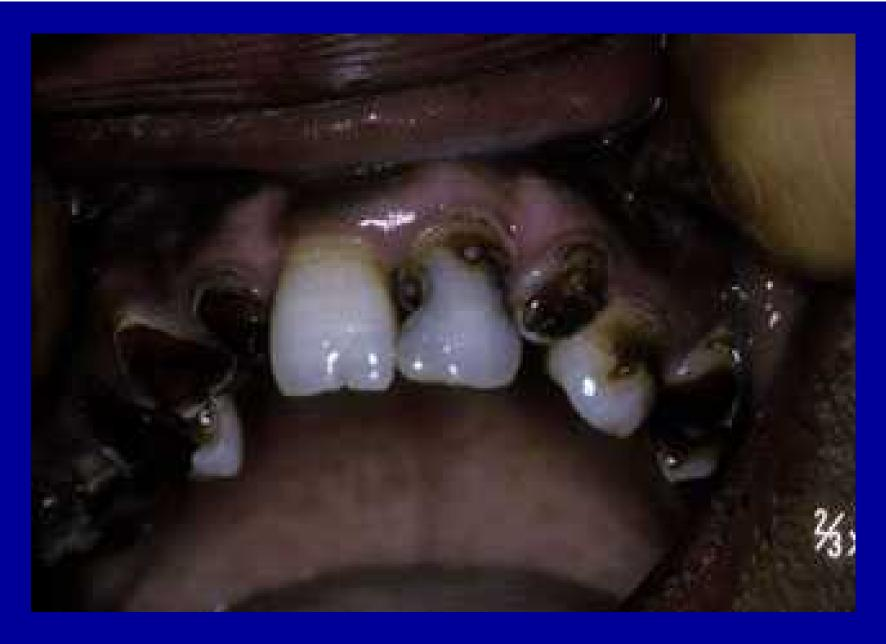

Dental Caries (Rampant Caries)

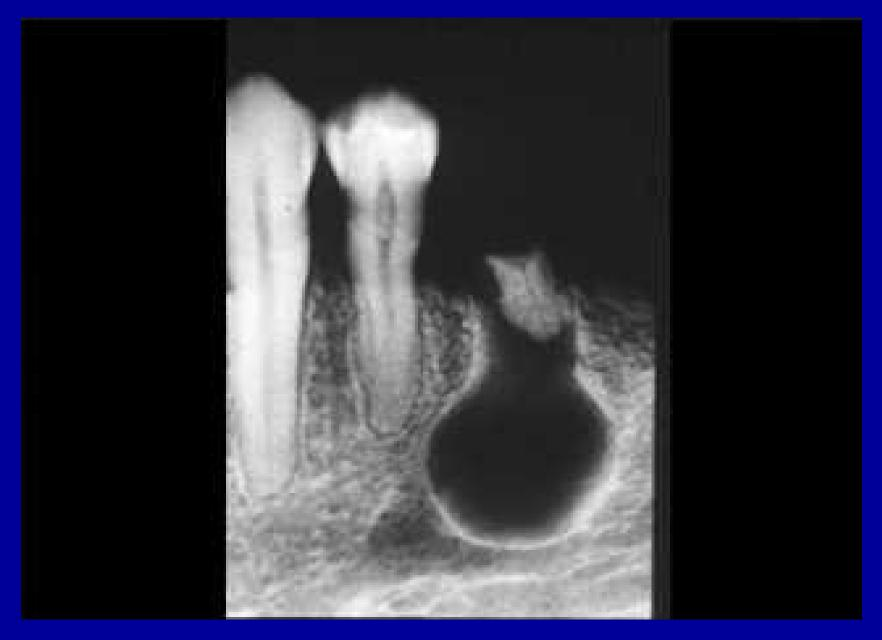

Residual root Associated with Periapical Cyst

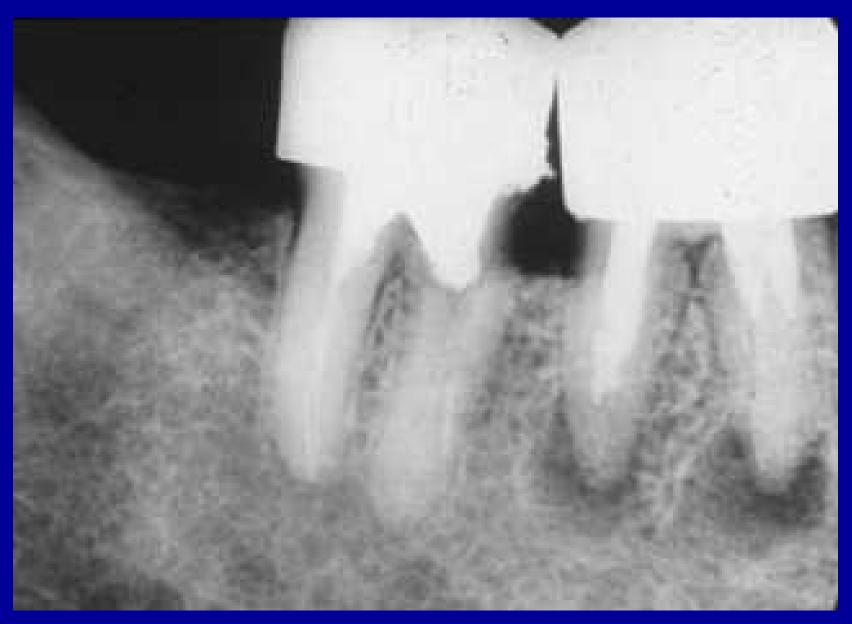

Periapical Lesion (Periapical Granuloma)

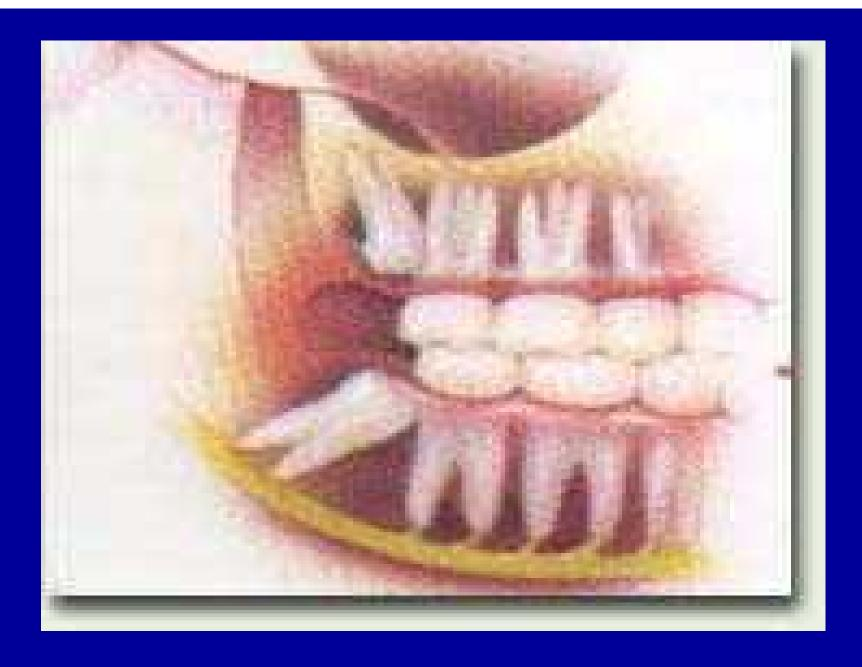

Impacted Wisdom teeth

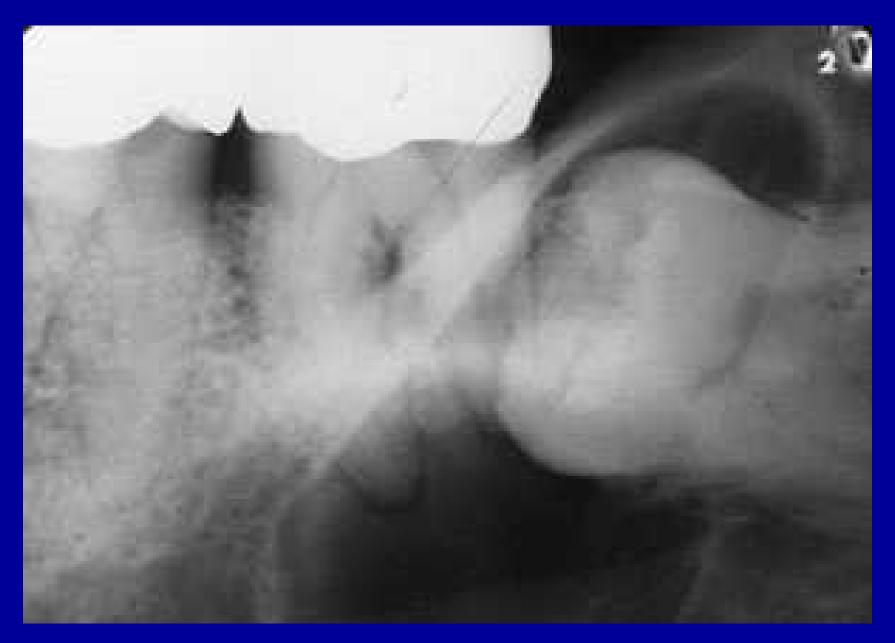

Impacted Lower Third Molar

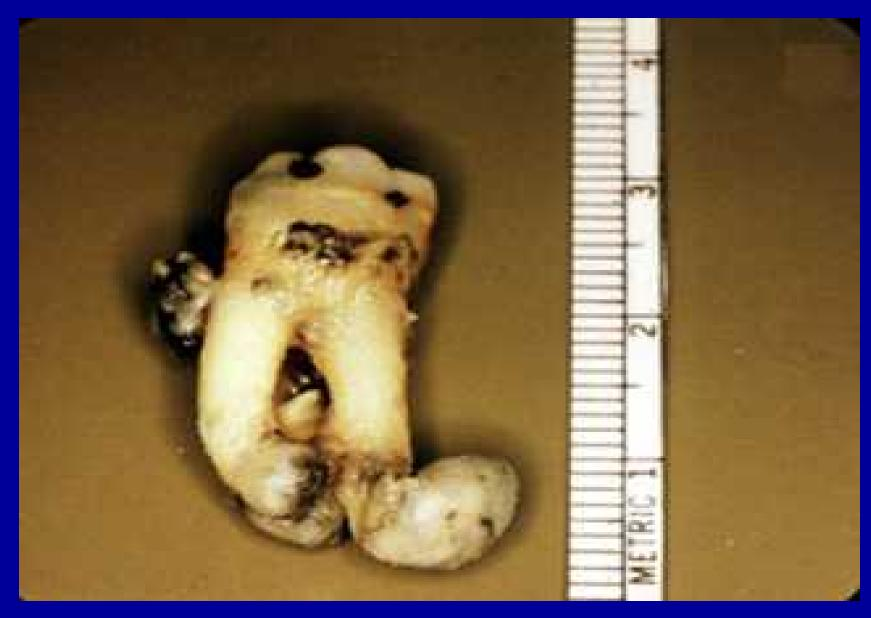

Periapical Lesion (Periapical Cyst)

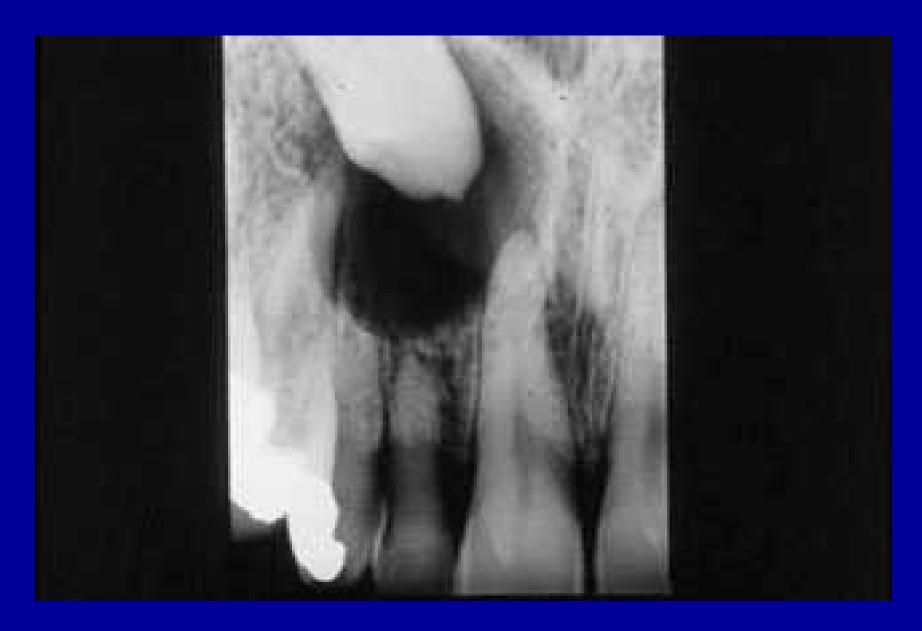

Dentigerous Cyst

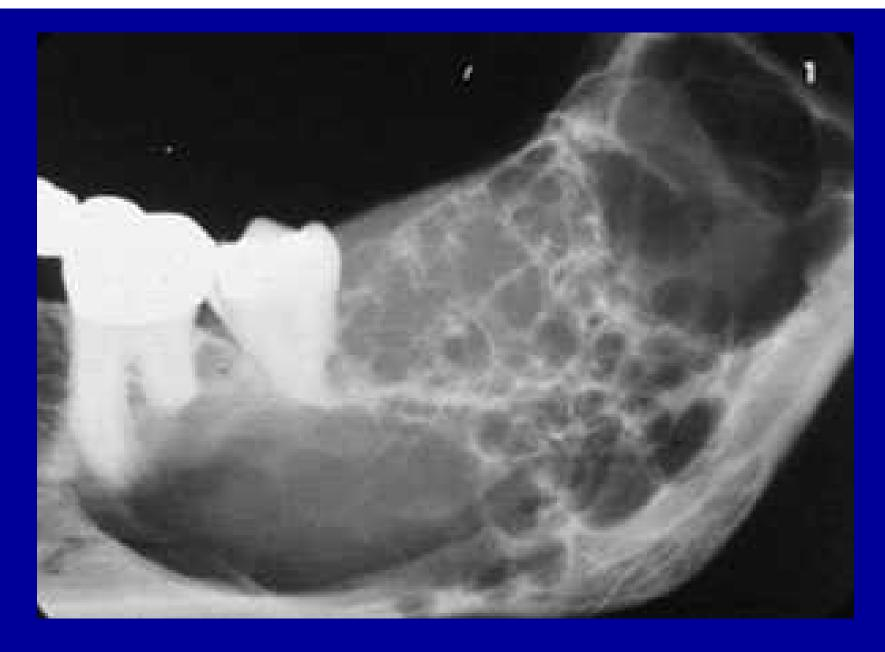

Jaw Lesion in The Posterior Mandible

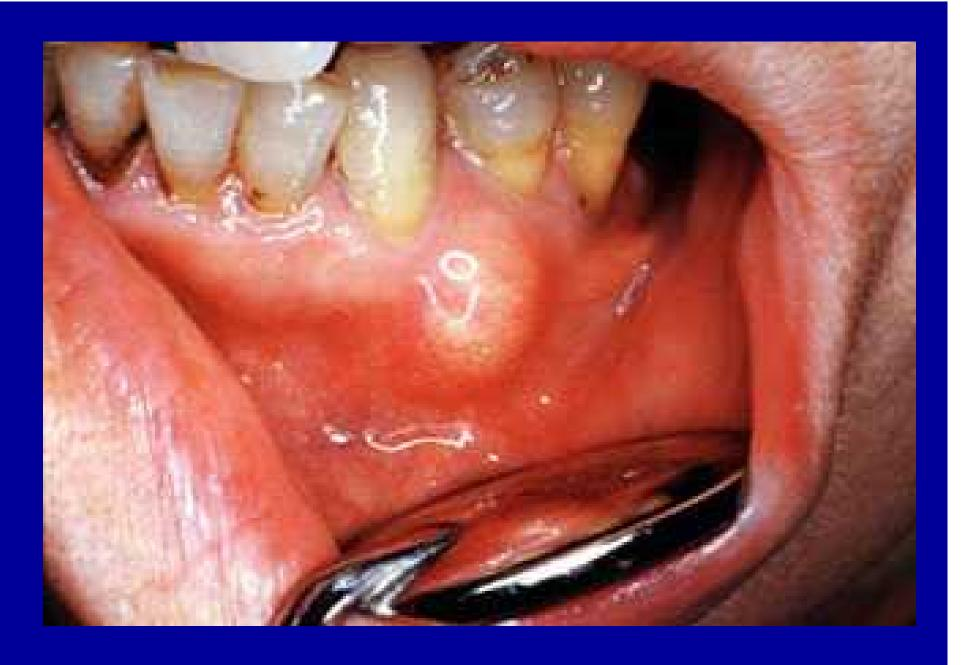

Gingival Cyst

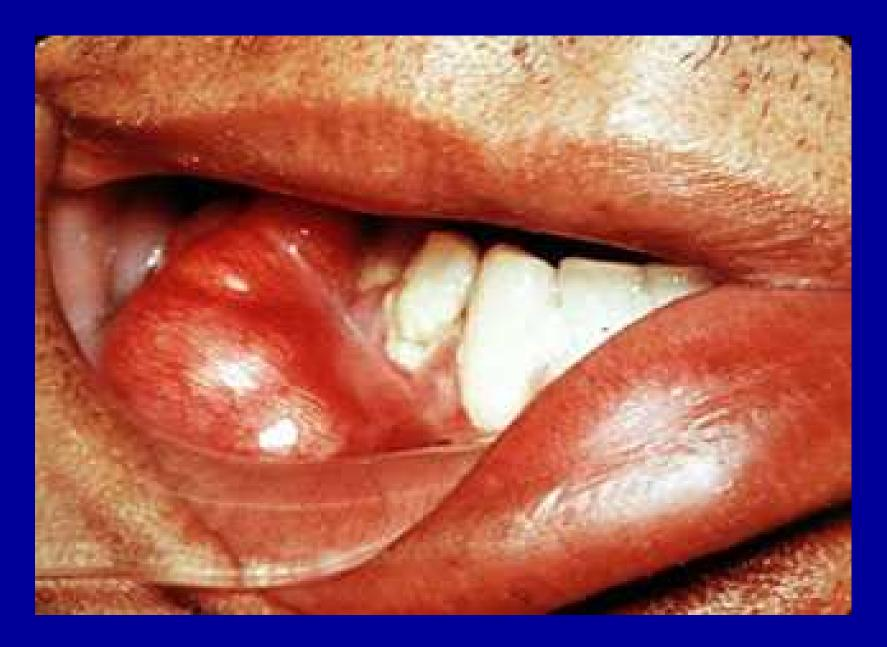

Malignant Tumor

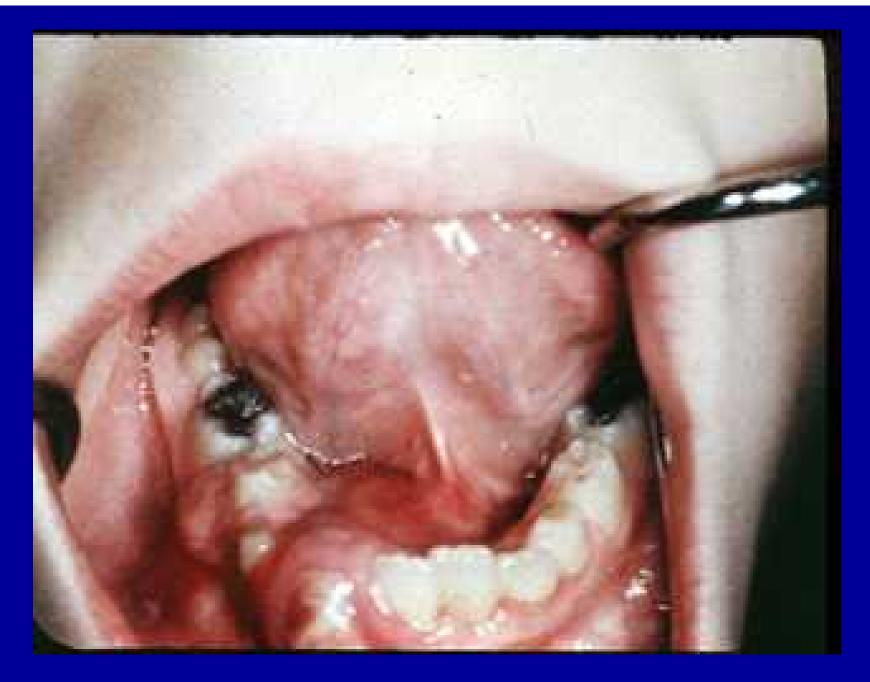

Malignant Tumor

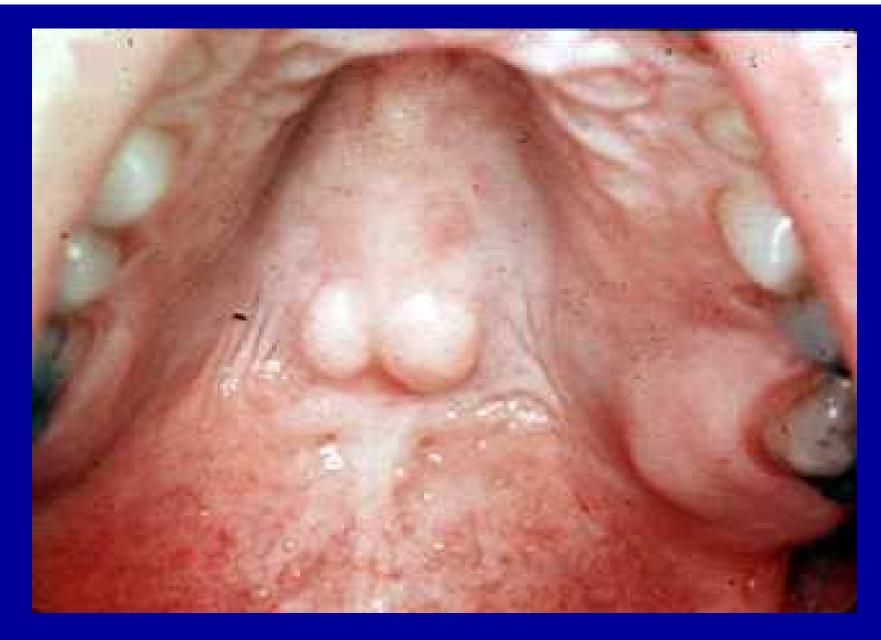

Maxillary Tori (Torus Palatinus)

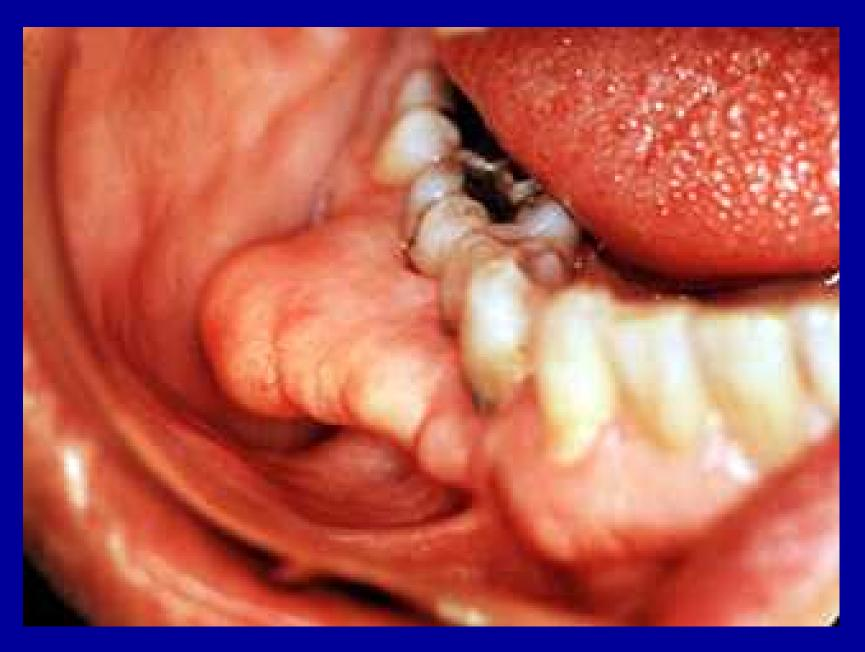

Bony Exostosis

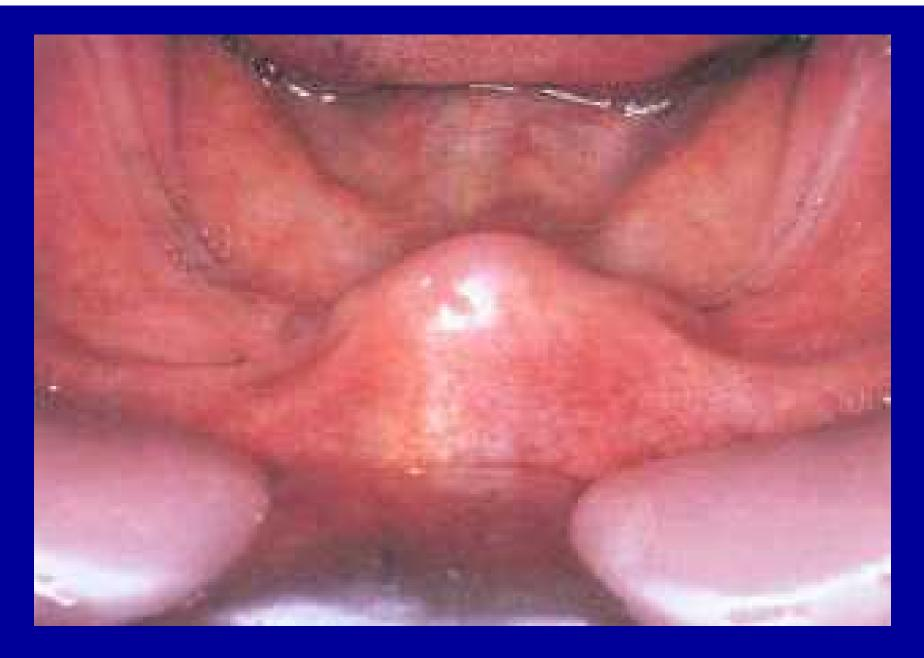

Prominent Genial Tubercles

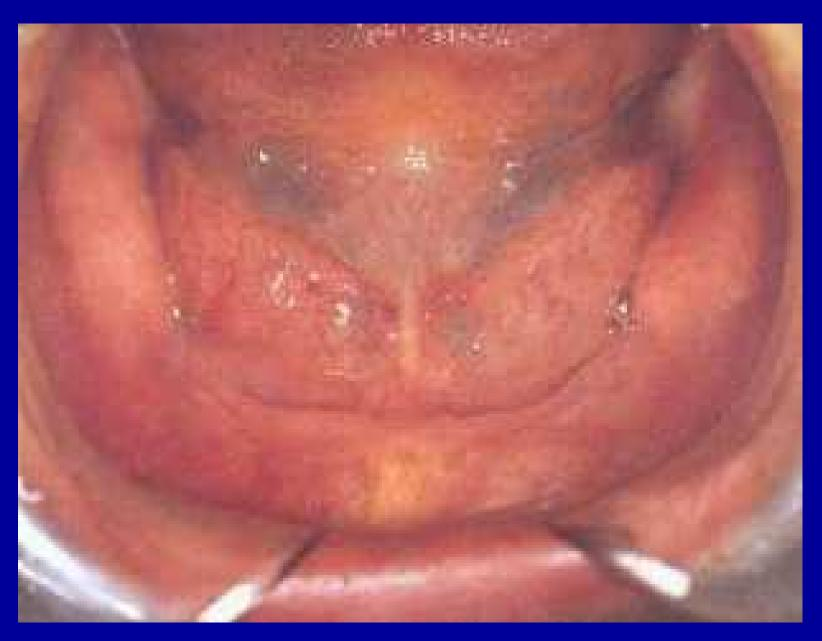

Mandibular Resorption

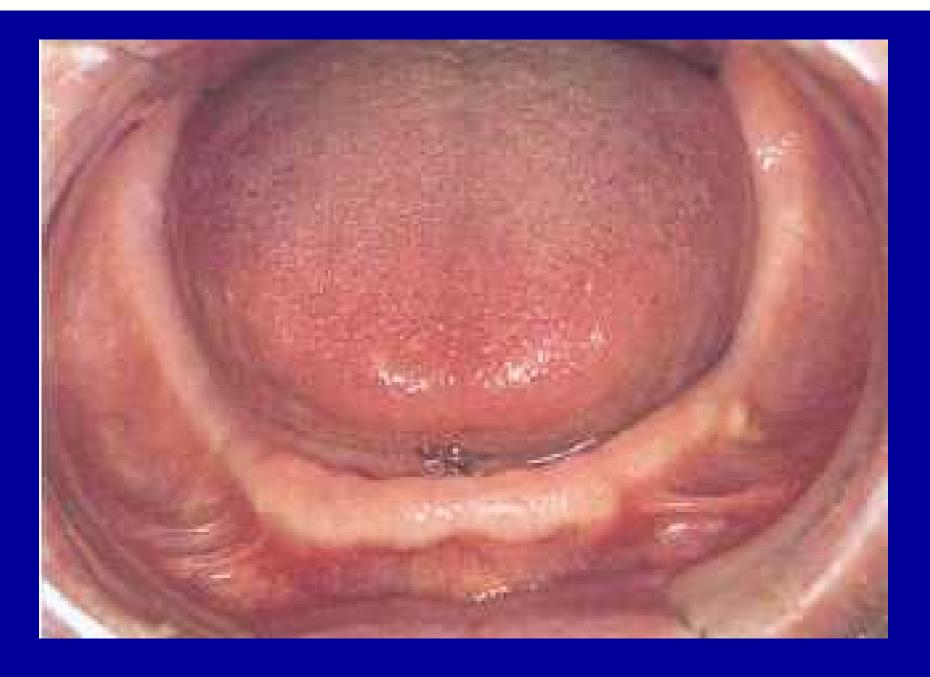

Early Mandibular Resorption

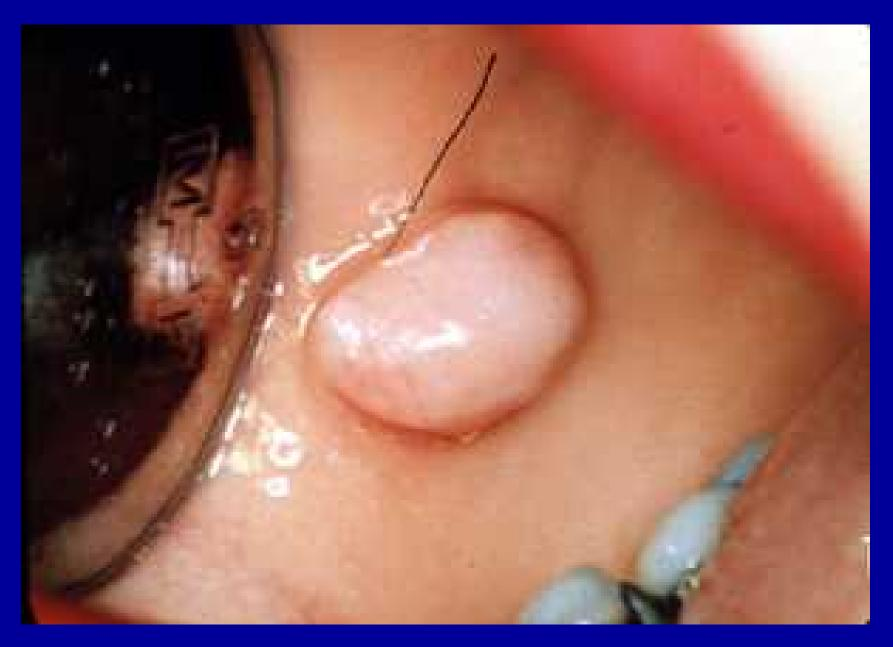

Mucous Membrane Lesion On The Buccal Mucosa

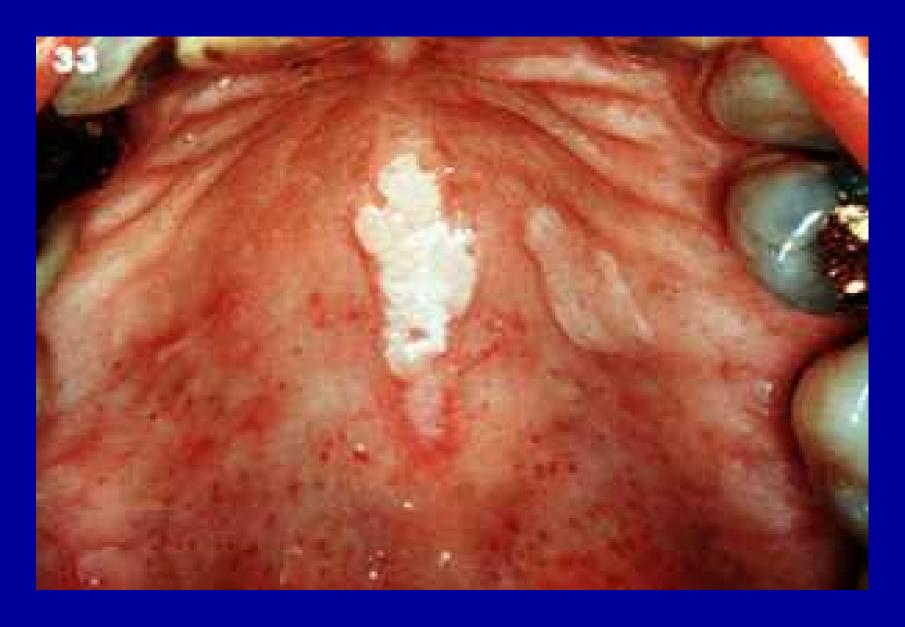

White Lesion (Hyperkeratinization in Masticatory Mucosa)

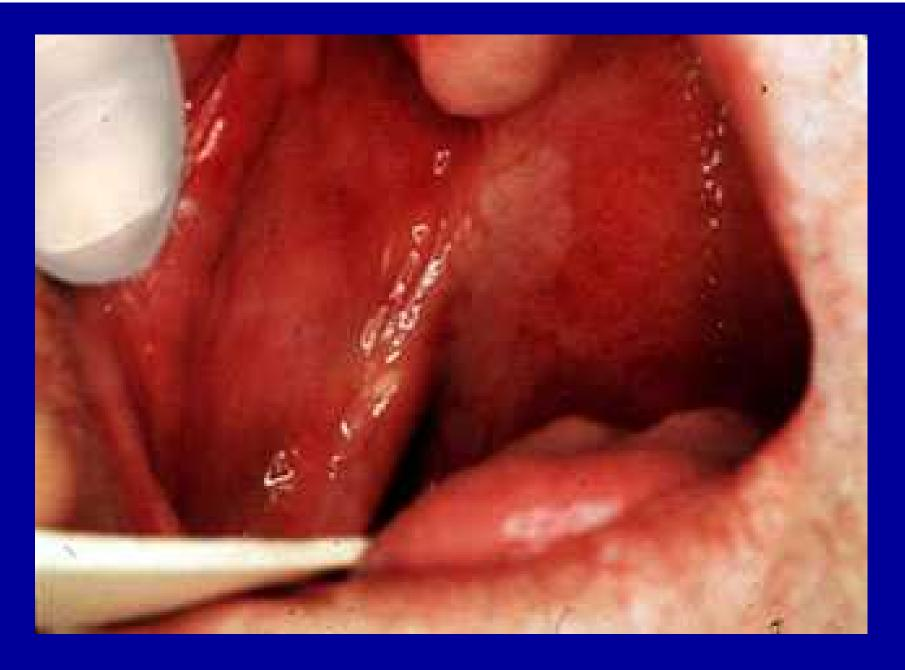

Hyperkeratosis (White Lesion On The soft palate

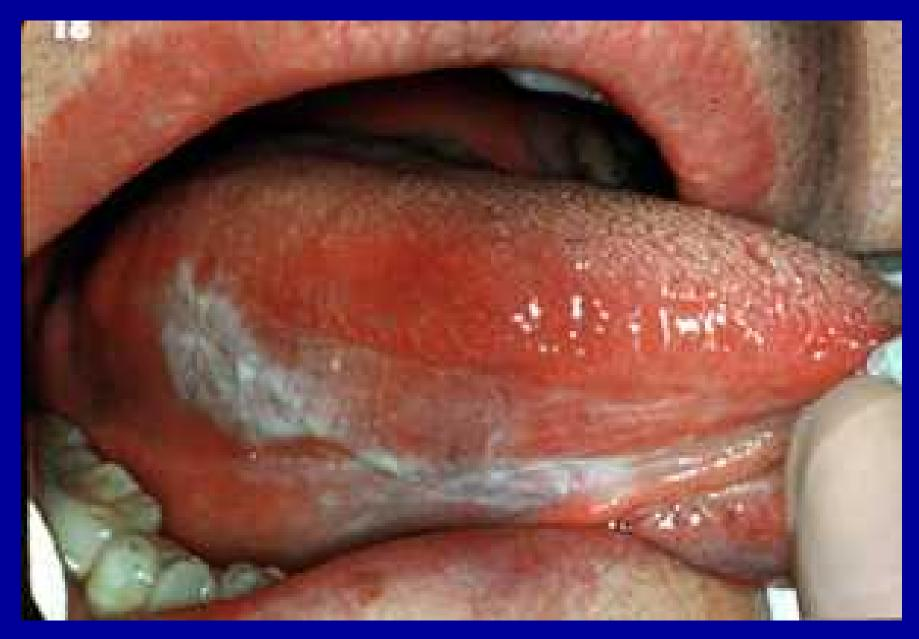

White Lesion (Keratin On The Lateral Border Of Tongue)

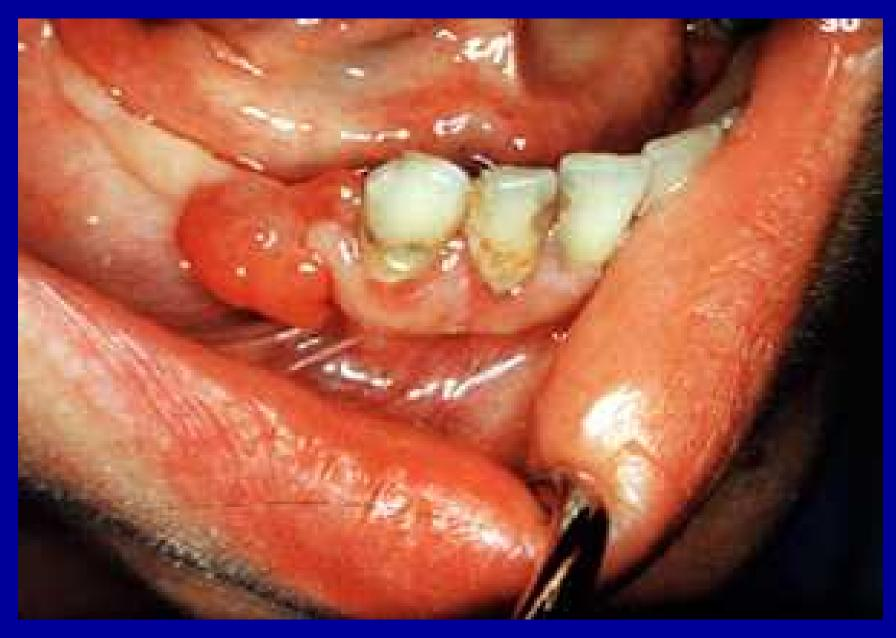

Red Lesion (Over growth of irritated granulation Tissue)

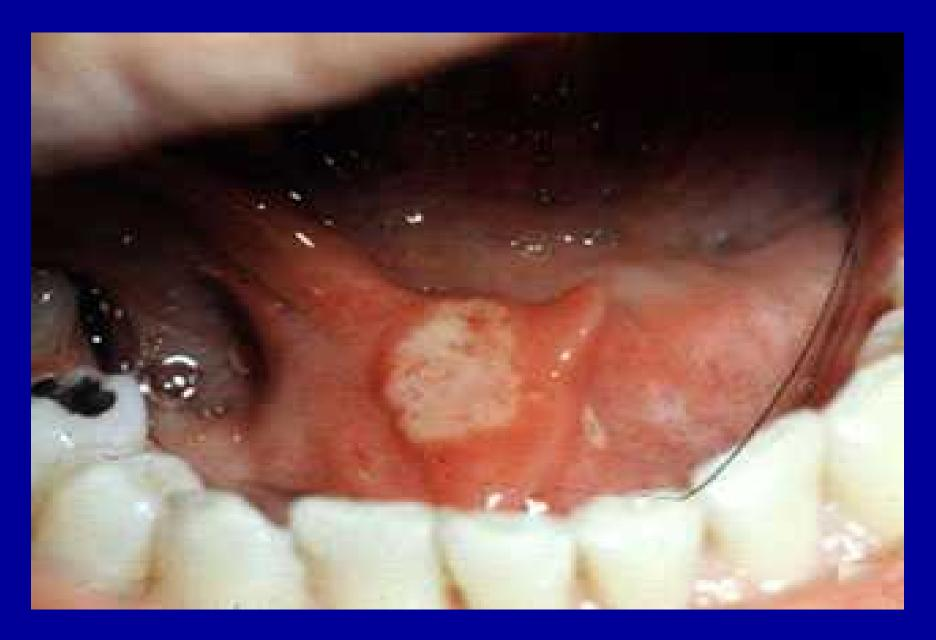

Aphthous Ulcer

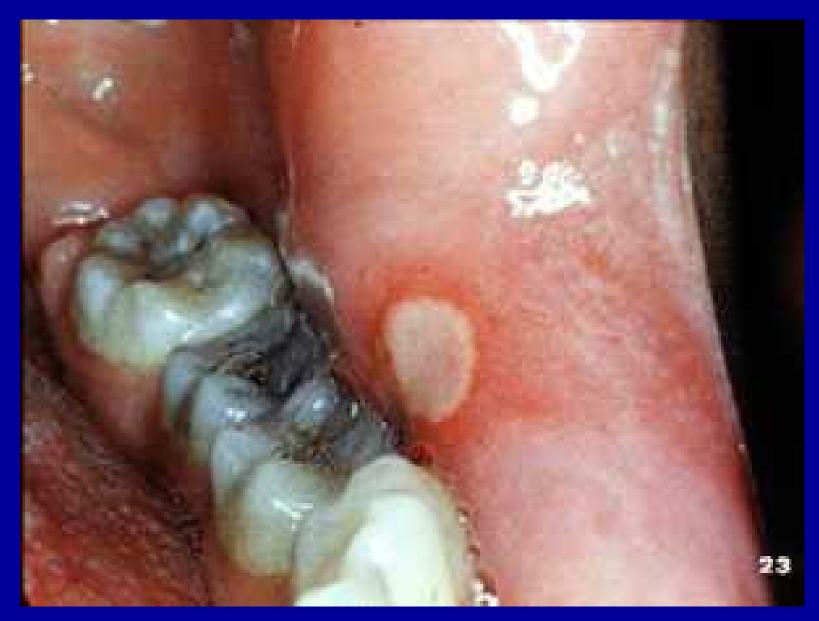

Acute Inflammatory Lesion

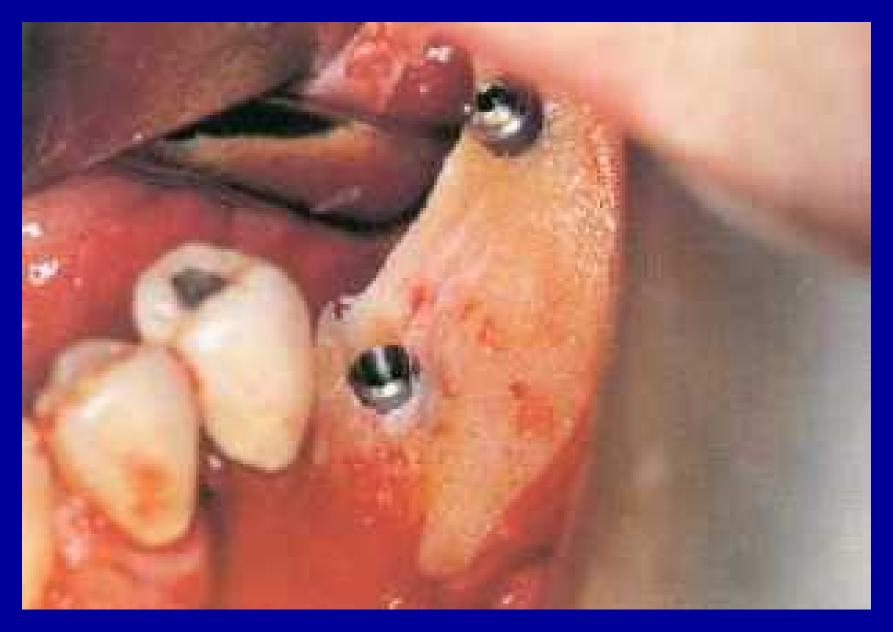

Surgical Procedure At Time Of Implant Insertion

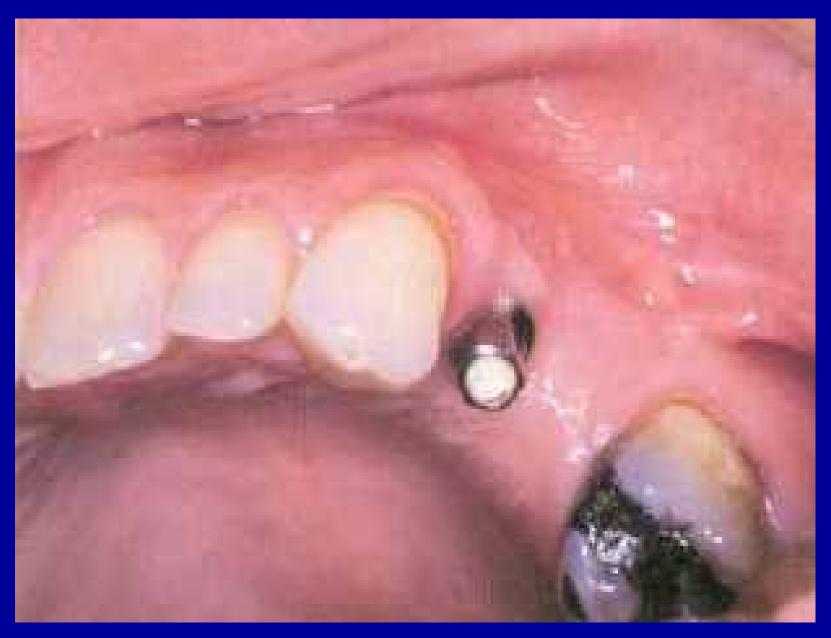

Single Tooth Implant In Place

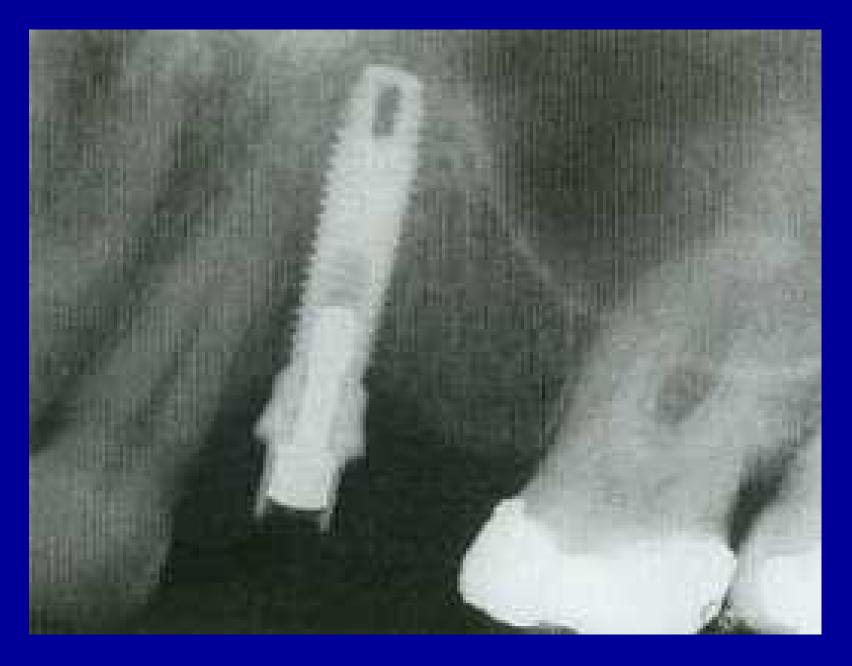

Radiograph of Superstructure To Be Fully Seated

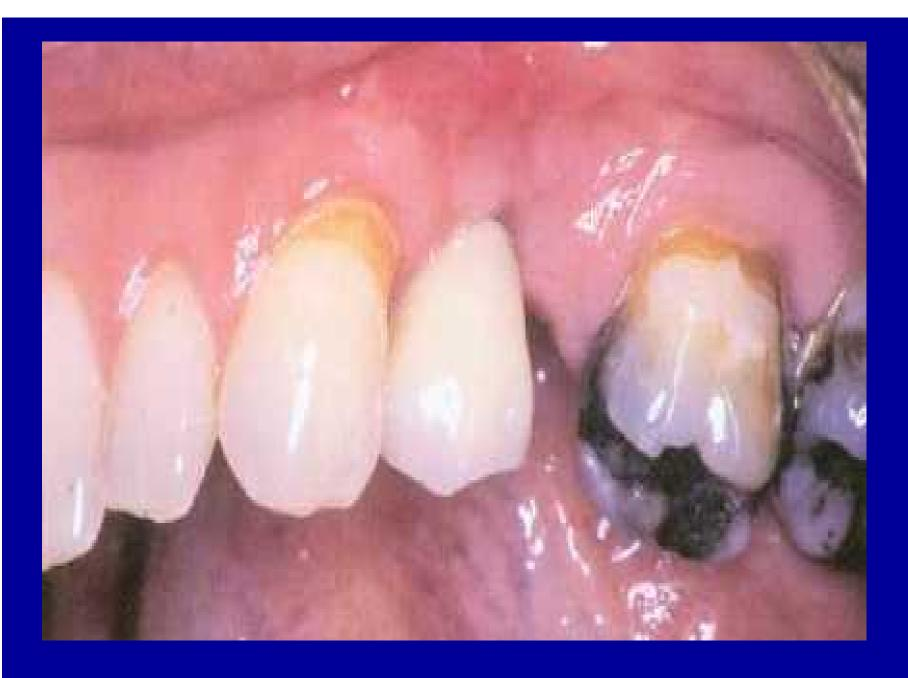

Ceramic Crown Replacement

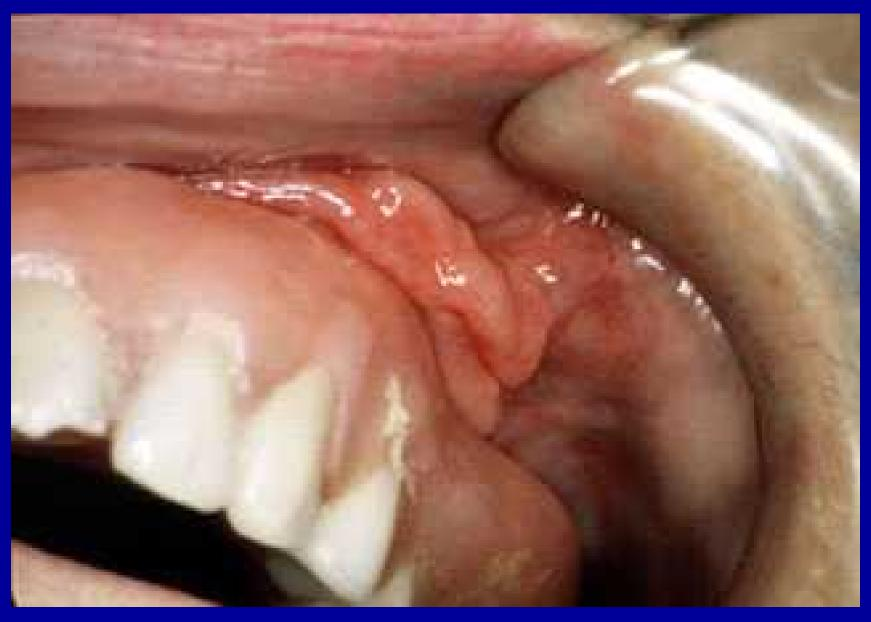

Inflammatory Fibrous Hyperplasia Caused by Denture Edge Irritation

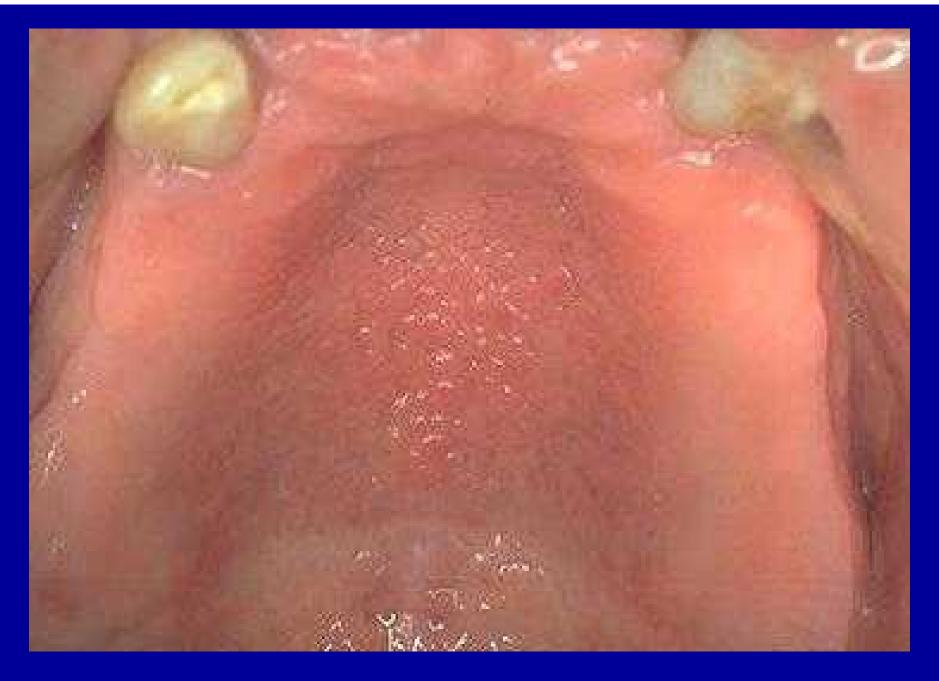

Papillary Hyperplasia

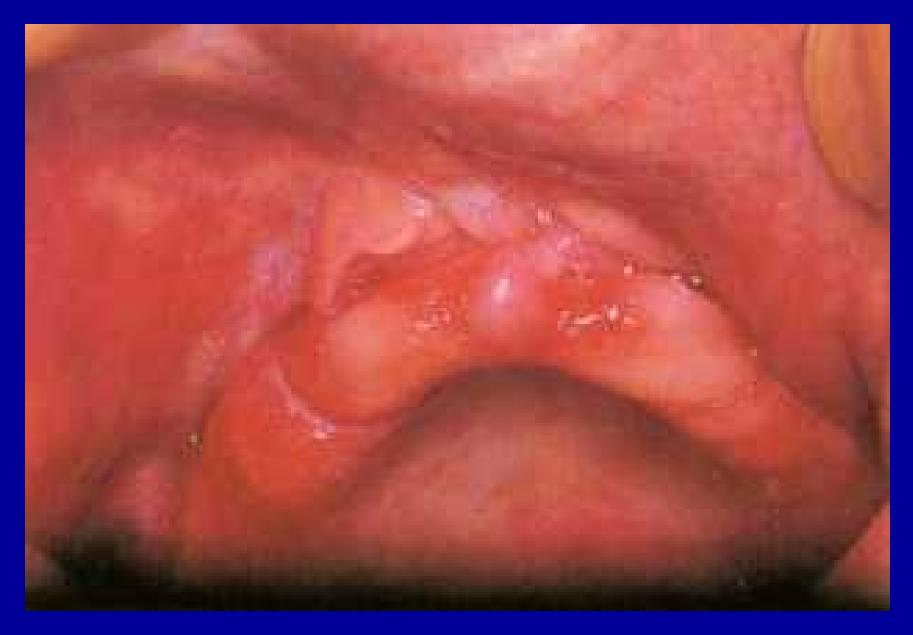

Denture Hyperplasia of upper ridge

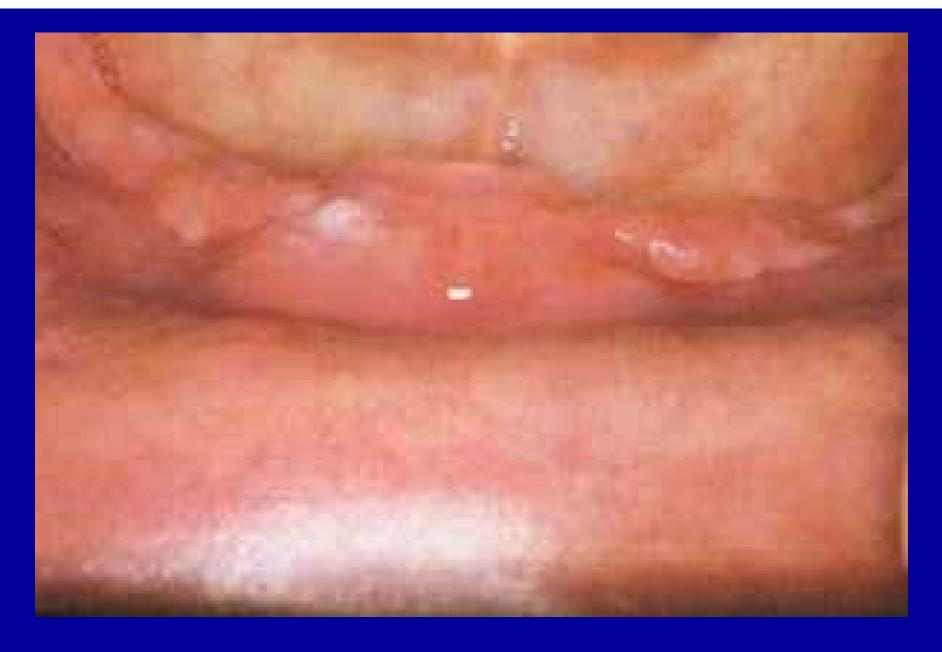

Denture Hyperplasia of lower ridge

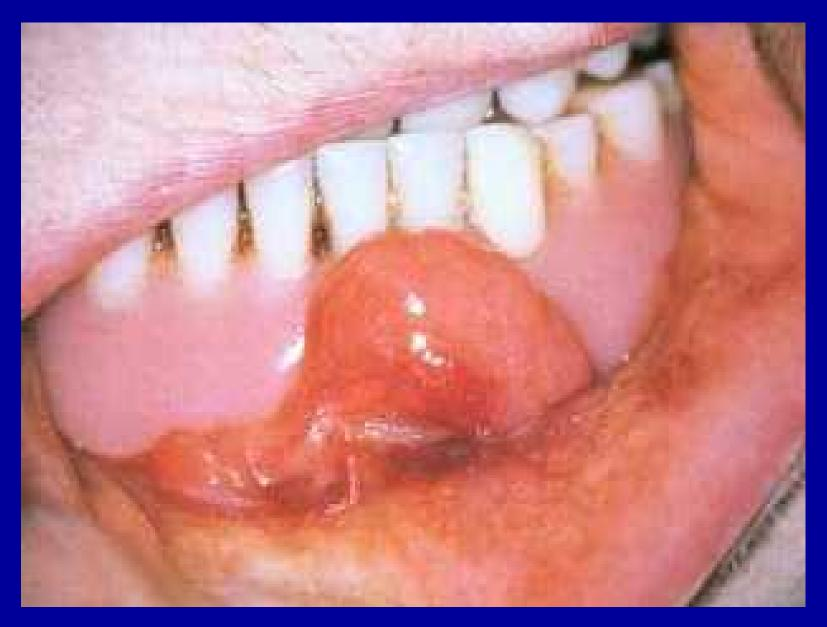

Causative Lower denture in Place

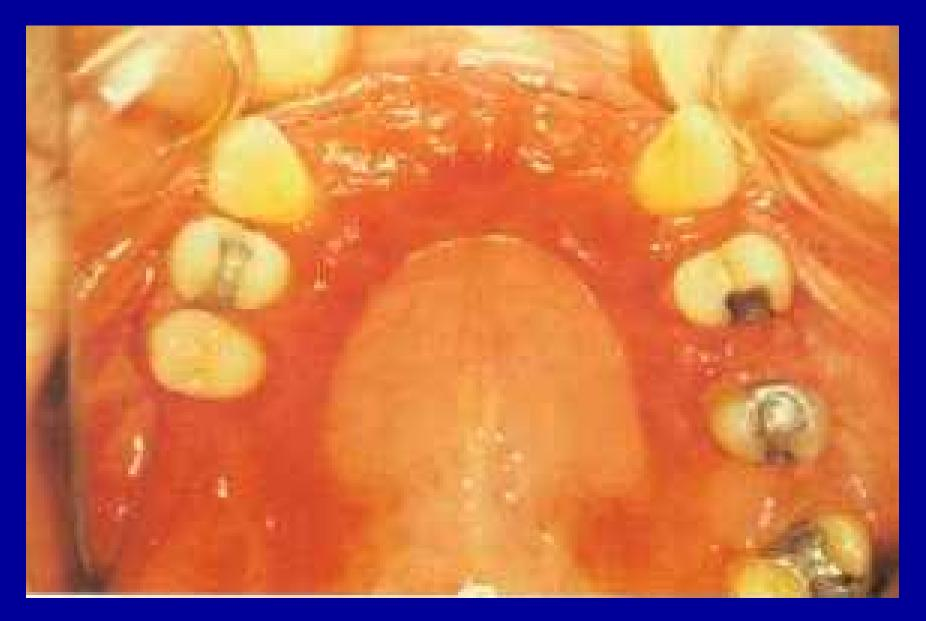

Denture Stomatitis (Upper Arch Under Co/Cr RPD

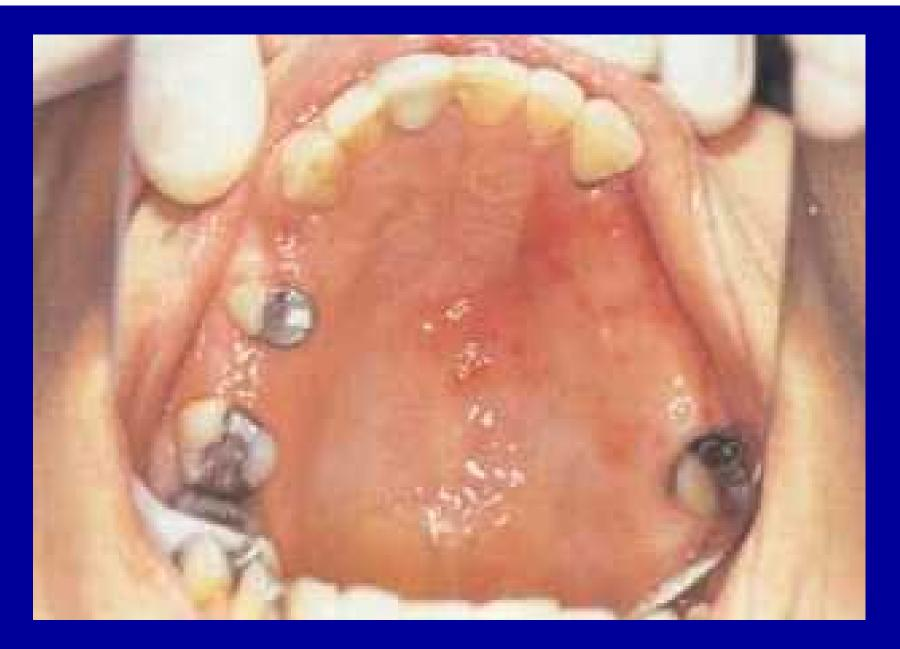

Burning From restoration Procedure























