Tibia, fibula, & tibiofibular joints

THE LEG, POSTERIOR COMPARTMENT

Dr. Ali Mohsin

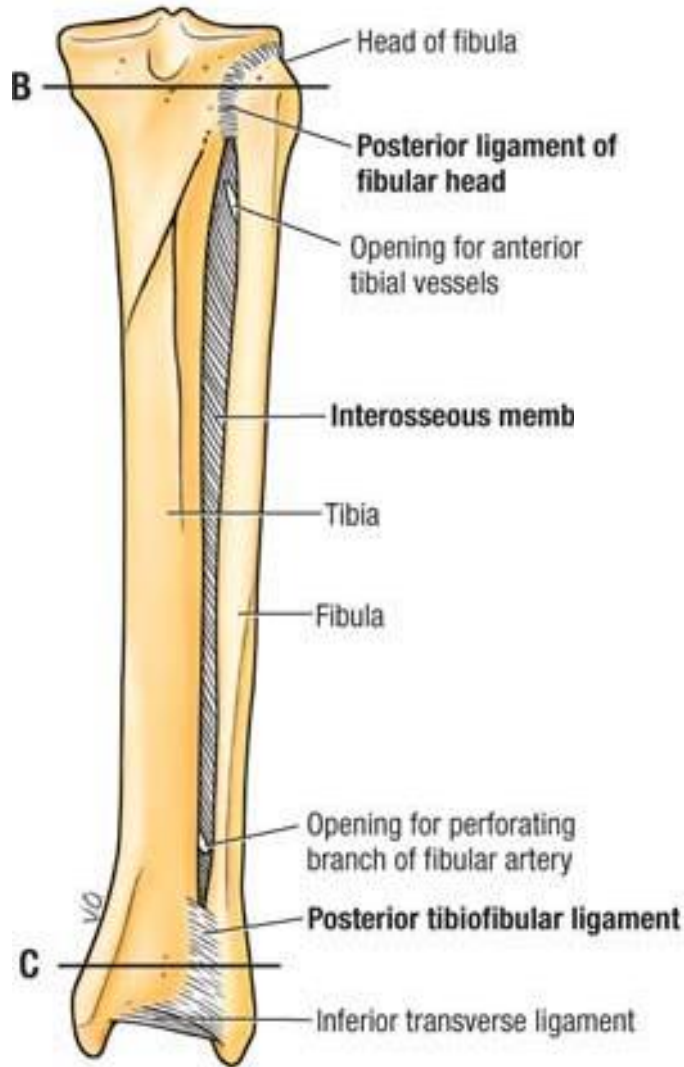

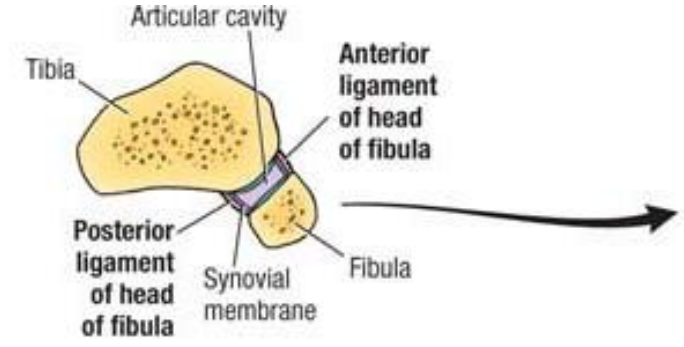

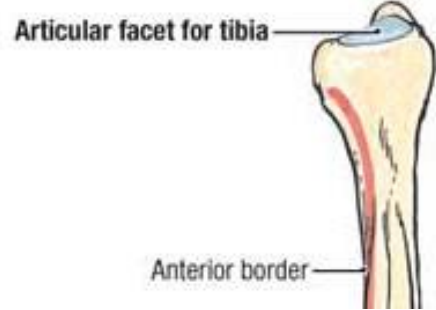

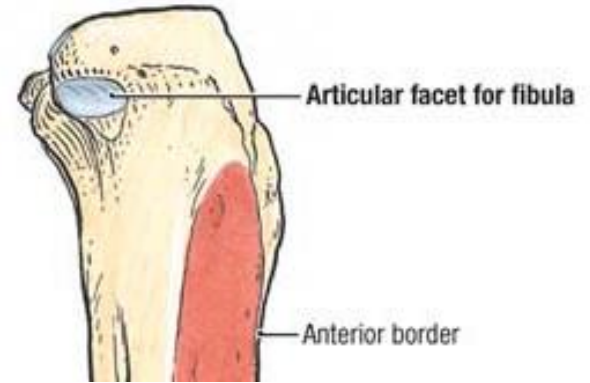

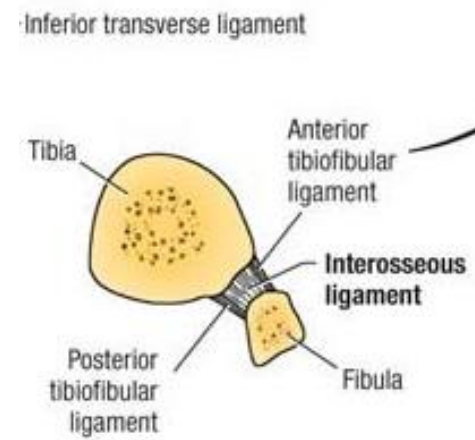

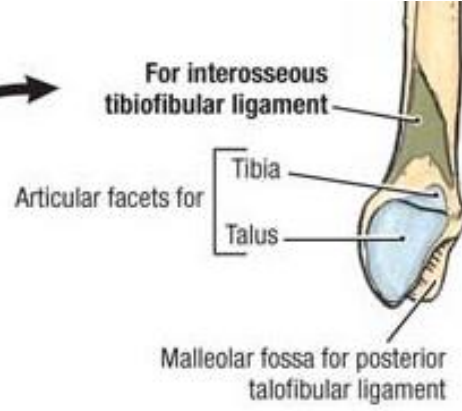

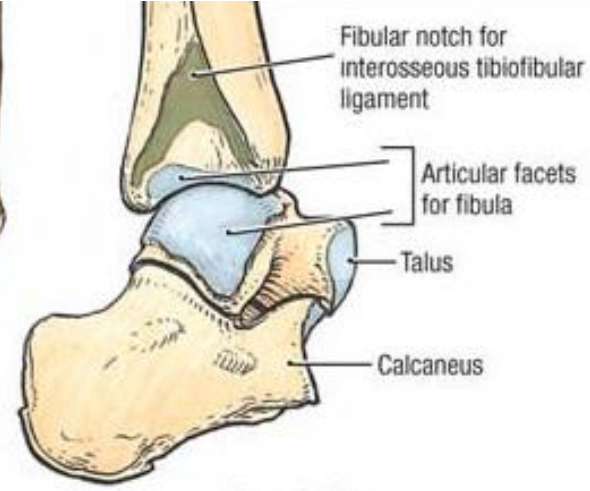

C. Transverse Section

D. Fibula, Medial View

Lateral View

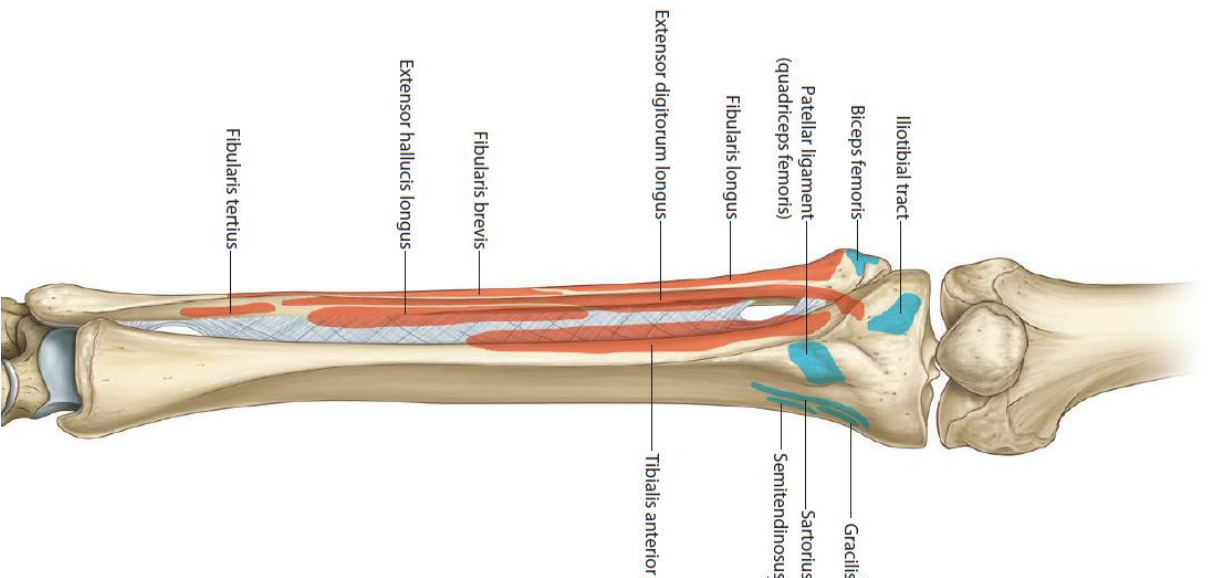

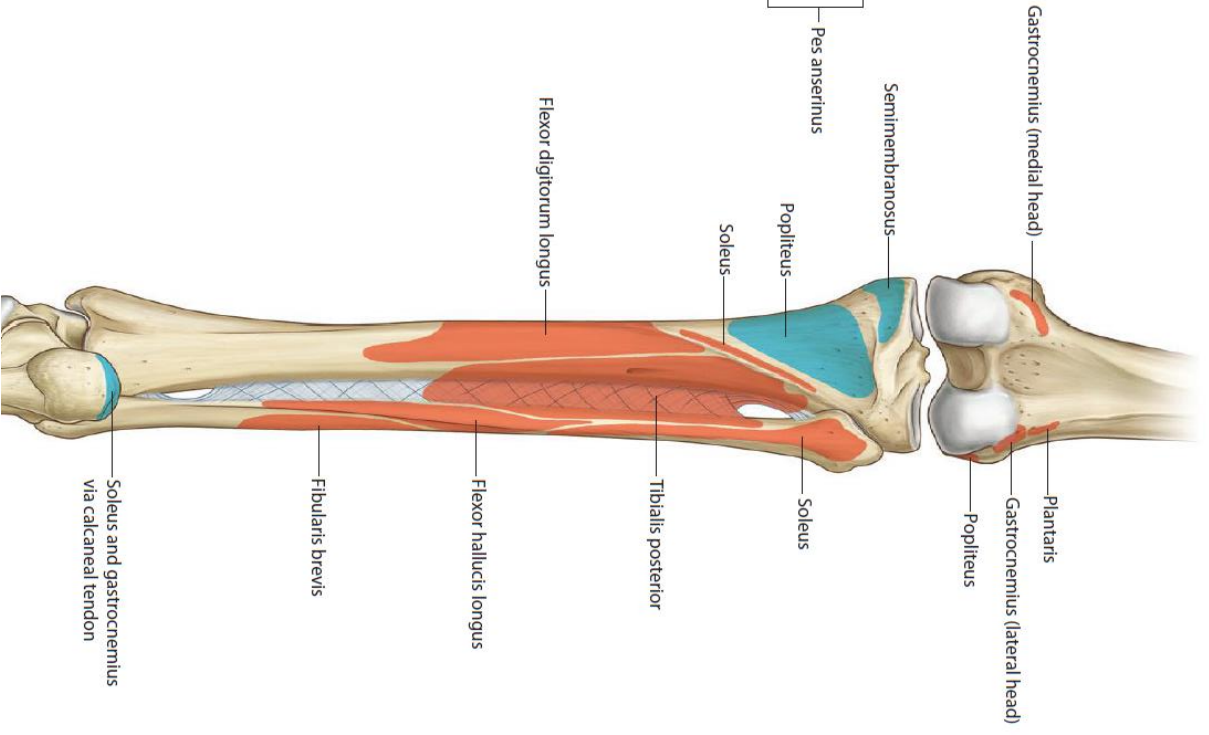

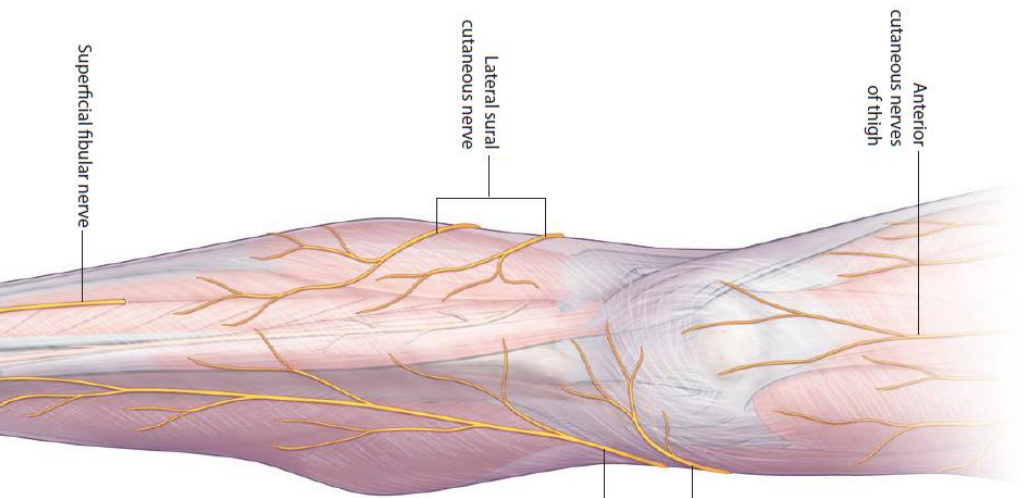

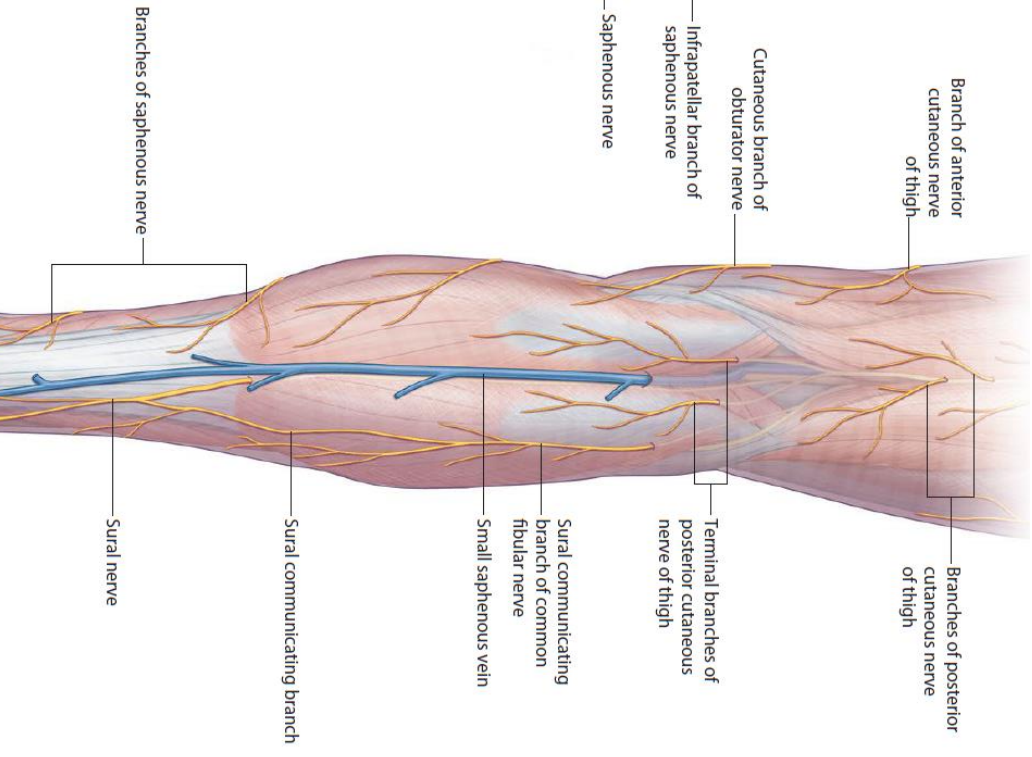

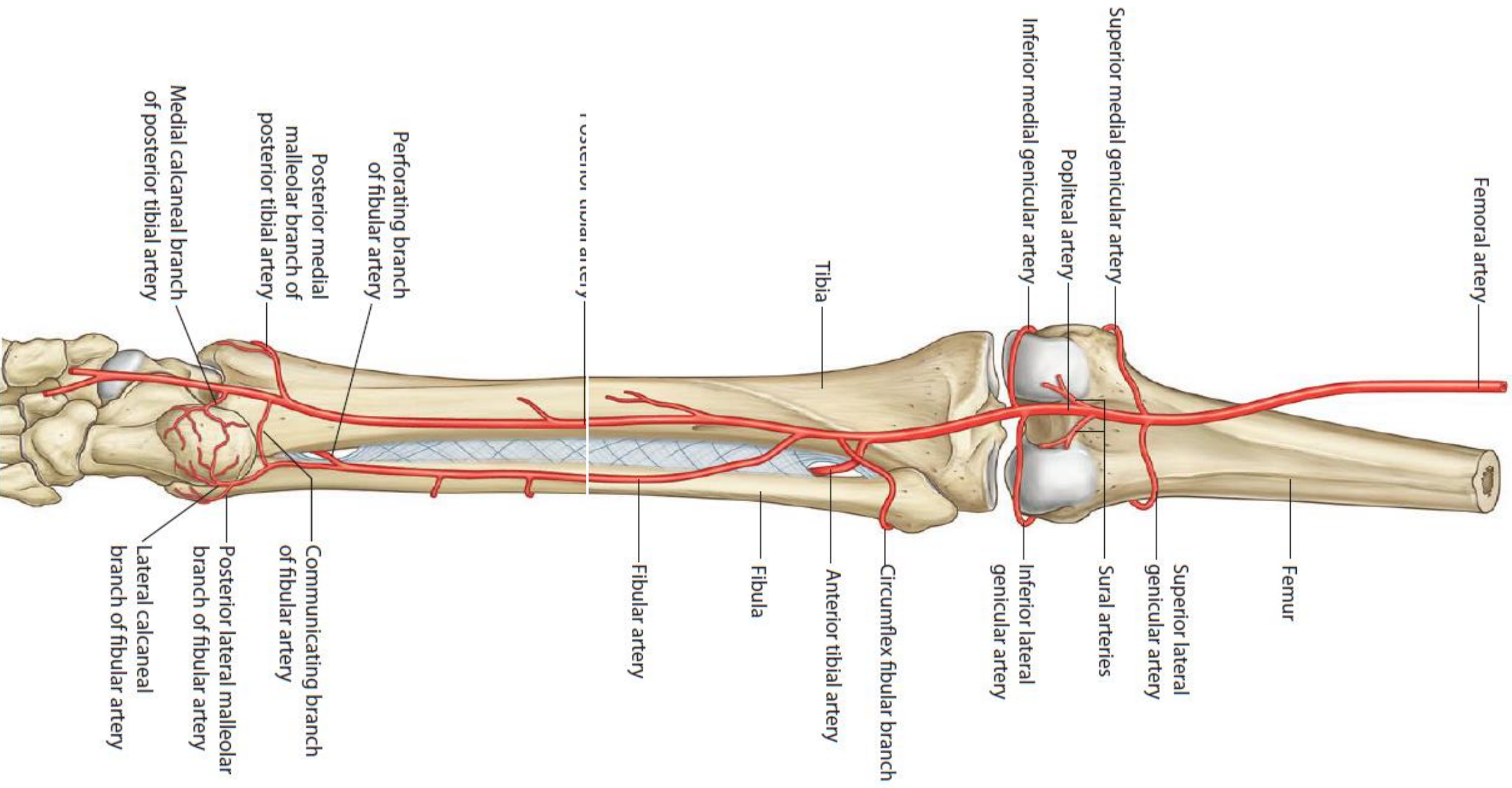

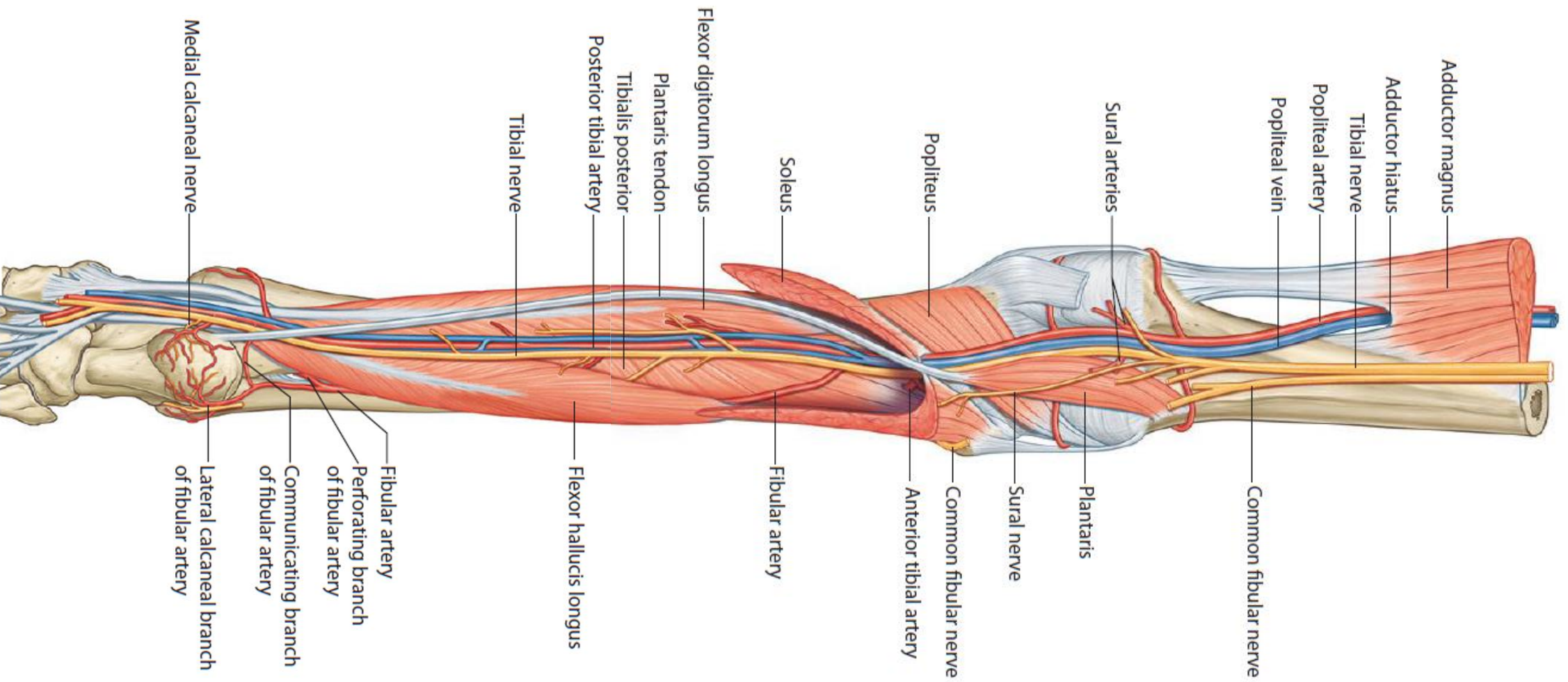

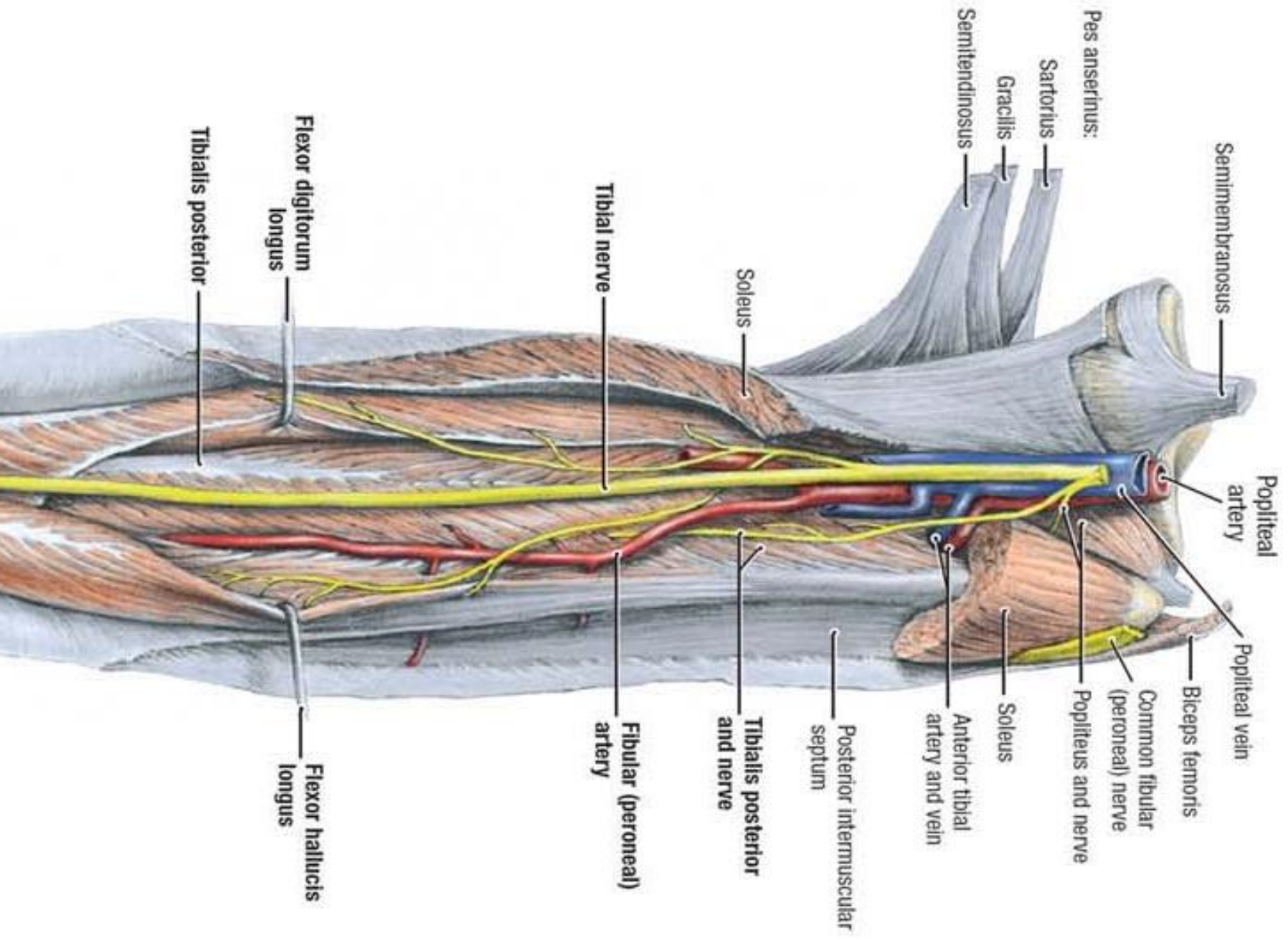

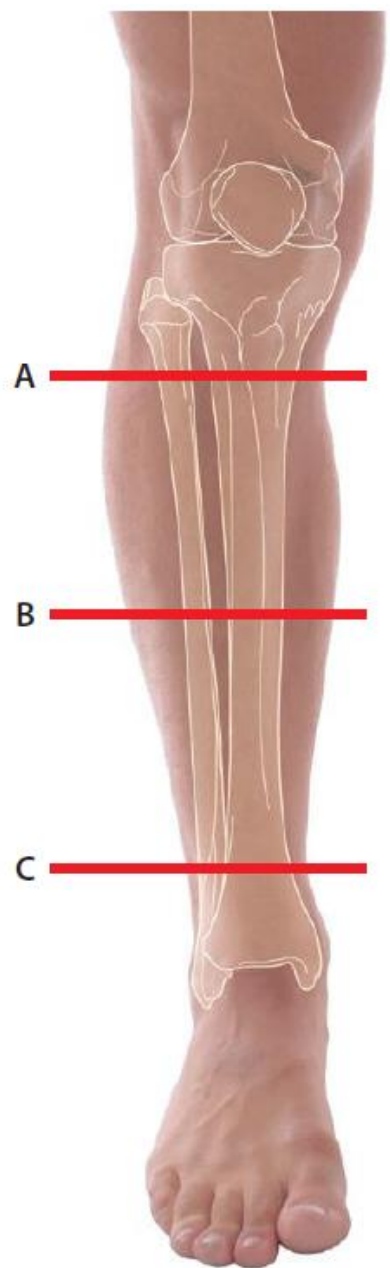

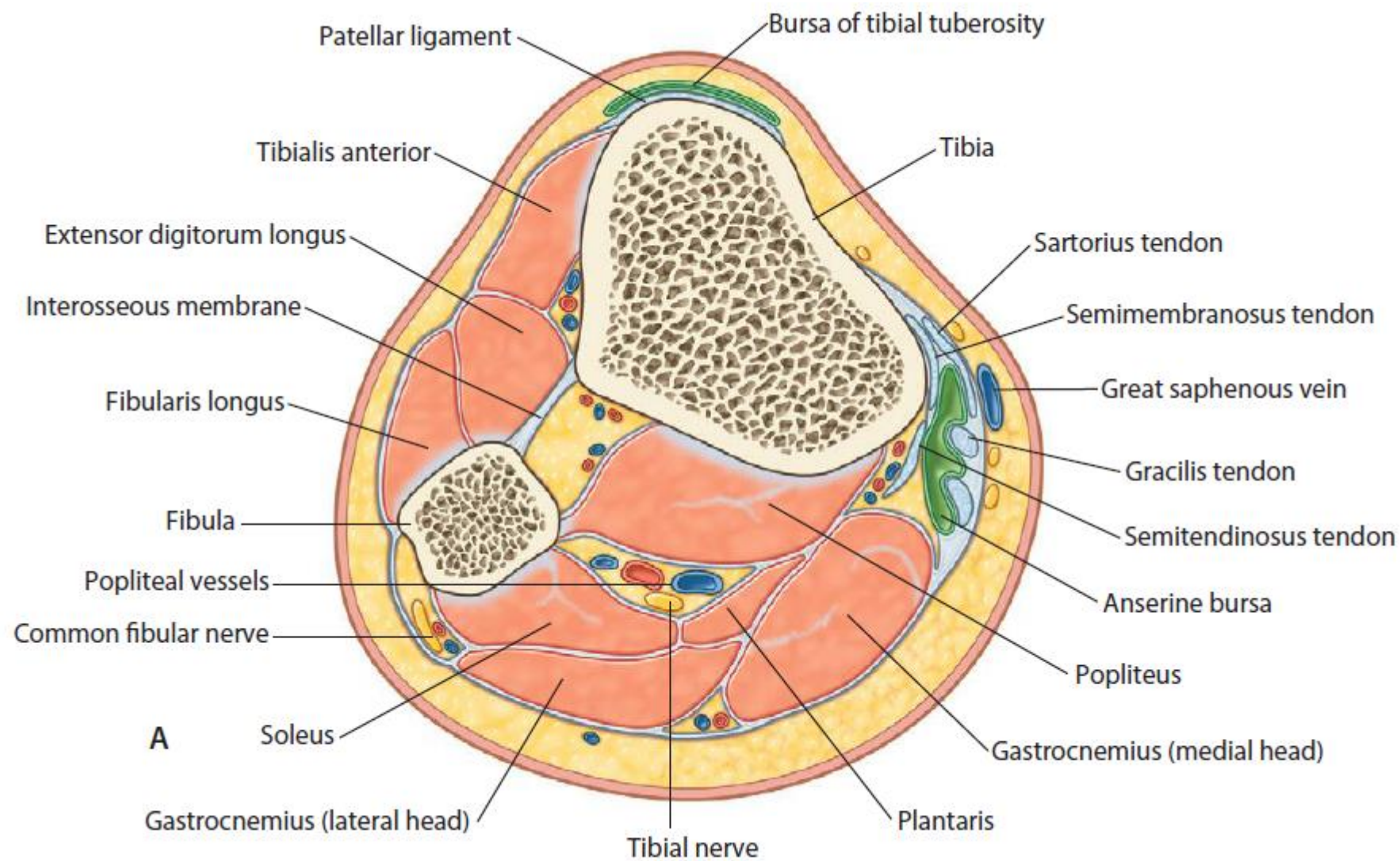

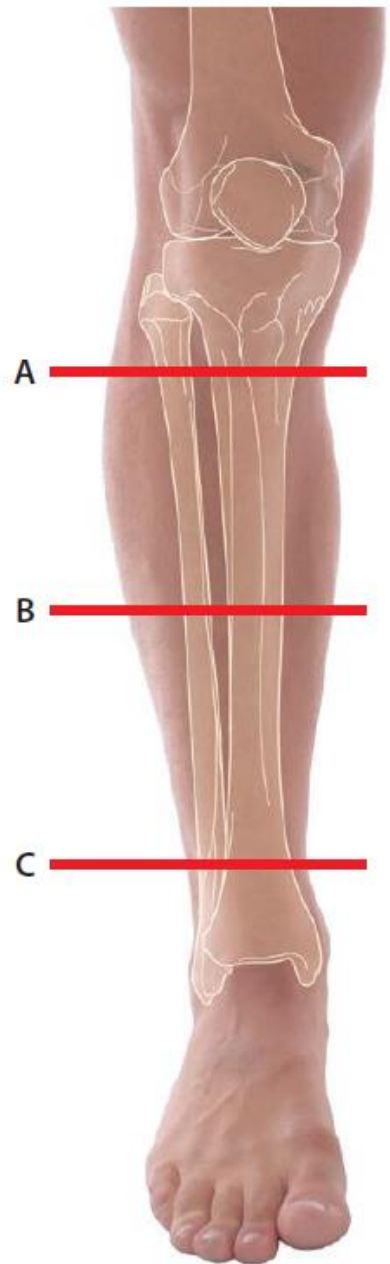

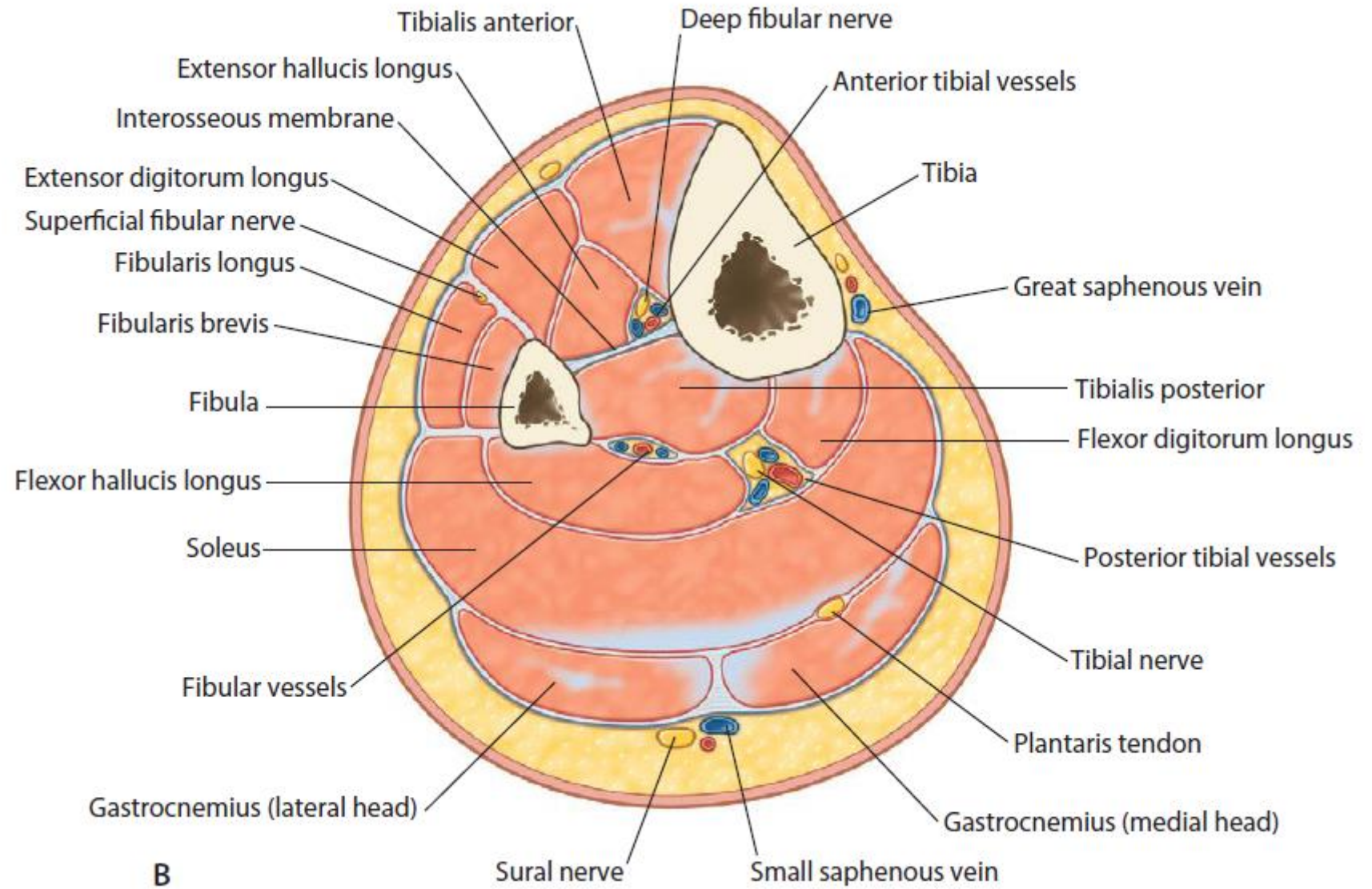

B

