

REPAIR BY CONNECTIVE TISSUE

DR. AYSER HAMEED

LEC.6

Healing or repair by connective tissue is encountered if:-

1. A severe or persistent (chronic) tissue injury that result in damage to parenchymal cells as well as the stromal framework.
2. Injury affects nondividing cells.

Under these conditions, repair occurs by replacement of the nonregenerated cells with connective tissue, or by a combination of regeneration of some cells and scar formation.

➤ **Repair begins within 24 hours** of injury by the emigration of fibroblasts and the induction of fibroblast and endothelial cell proliferation.

➤ **By 3 to 5 days**, a specialized type of tissue that is characteristic of healing, called **granulation tissue** is apparent. The term granulation tissue derives from the pink, soft, granular gross appearance, such as that seen beneath the scab of a skin wound.

Its microscopic appearance is characterized by proliferation of fibroblasts and new thin-walled, delicate capillaries (angiogenesis), in a loose ECM. Granulation tissue then progressively accumulates connective tissue matrix, eventually resulting in the formation of a scar, which may remodel over time.

Granulation tissue formation in wound healing



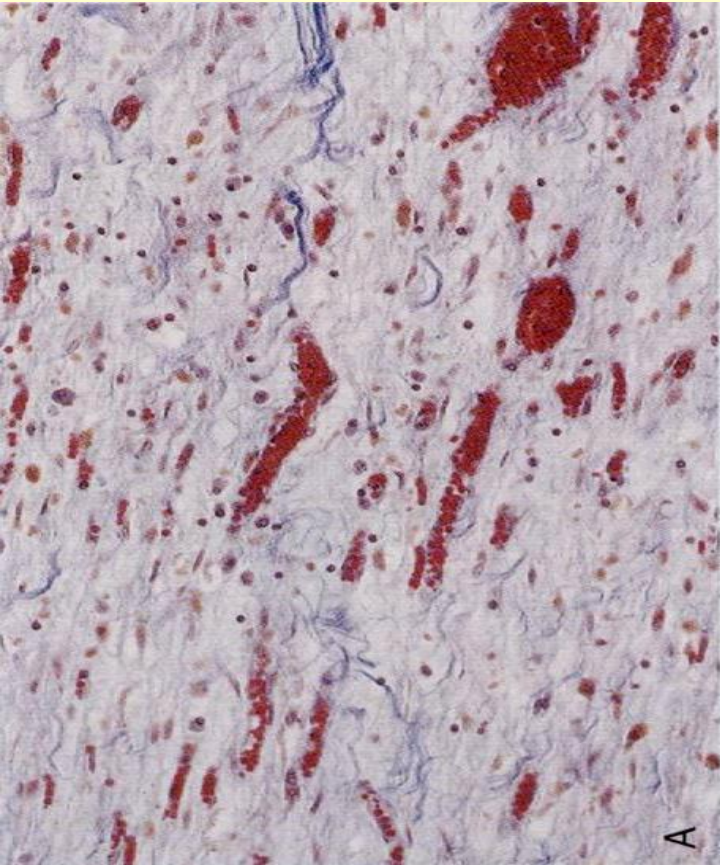

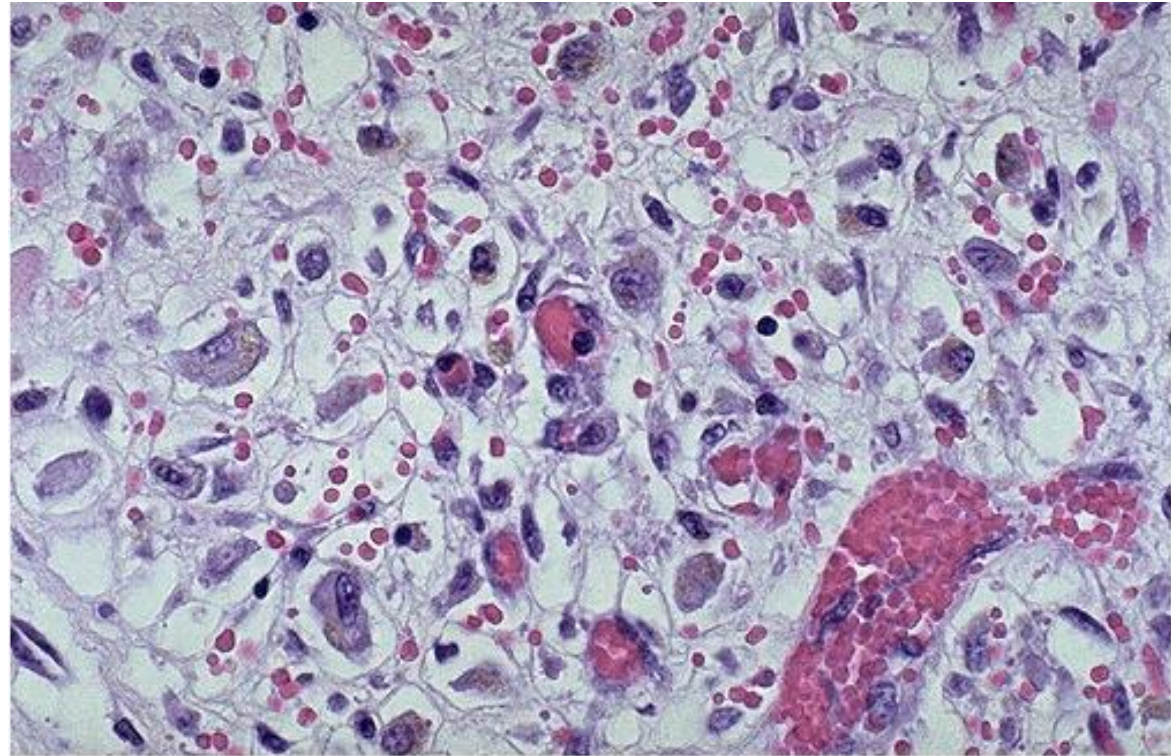

Rt. There are numerous blood vessels, edema, and a loose extracellular matrix containing occasional inflammatory cells.

Lt. at high magnification, granulation tissue has capillaries, fibroblasts, and a variable amount of inflammatory cells.

Repair by connective tissue deposition consists of four sequential processes:

- Formation of new blood vessels (angiogenesis).
- Migration and proliferation of fibroblasts.
- Deposition of ECM (scar formation).
- Maturation and reorganization of the fibrous tissue (remodeling).

■ **Angiogenesis (neovascularization)**

The preexisting vessels send out capillary sprouts to produce new vessels.

Angiogenesis is a critical process in:-

1. Healing at sites of injury.
2. The development of collateral circulations at sites of ischemia.
3. In allowing tumors to increase in size beyond the limits of their original blood supply.

It has recently been found that endothelial precursor cells may migrate from the bone marrow to areas of injury and participate in angiogenesis at these sites. Much work has been done to understand the mechanisms underlying angiogenesis, and therapies to either enhance the process (e.g., to improve blood flow to a heart ruined by coronary atherosclerosis) or inhibit it (to interfere with tumor growth) are being developed.

New vessels formed during angiogenesis are leaky.

This leakiness explains why granulation tissue is often edematous, and accounts in part for the edema that may persist in healing wounds long after the acute inflammatory response has resolved. Several factors induce angiogenesis, but the most important are **VEGF** and basic fibroblast growth factor (**FGF-2**).

❖ **VEGF** stimulates both proliferation and motility of endothelial cells, thus initiating the process of capillary sprouting. In angiogenesis involving endothelial cell precursors from the bone marrow, VEGF acts through VEGFR-2 to mobilize these cells from the bone marrow and to induce proliferation and motility of these cells at the sites of angiogenesis.

■ Migration of Fibroblasts and ECM Deposition (Scar Formation):-

Scar formation builds on the granulation tissue framework of new vessels and loose ECM that develop early at the repair site. It occurs in two steps:

1. Migration and proliferation of fibroblasts into the site of injury, and
2. Deposition of ECM by these cells.

The recruitment and stimulation of fibroblasts is driven by many growth factors, including PDGF.

One source of this factor is the activated endothelium, but more importantly, growth factors are also elaborated by inflammatory cells.

Macrophages, in particular, are important cellular constituents of granulation tissue, and besides clearing extracellular debris and fibrin at the site of injury, they elaborate a host of mediators that induce fibroblast proliferation and ECM production.

Mast cells and lymphocytes can contribute directly or indirectly to fibroblast proliferation and activation.

As healing progresses, the number of proliferating fibroblasts and new vessels decreases; however, the fibroblasts progressively become more synthetic, and hence there is increased deposition of ECM. Collagen synthesis, in particular, is critical to the development of strength in a healing wound site.

Collagen synthesis by fibroblasts begins early in wound healing (days 3 to 5) and continues for several weeks, depending on the size of the wound.

The same growth factors that regulate fibroblast proliferation also participate in stimulating ECM synthesis. Net collagen accumulation, however, depends not only on increased synthesis but also on diminished collagen degradation.

Ultimately, the granulation tissue scaffolding evolves into a scar composed of largely inactive, spindle-shaped fibroblasts, dense collagen, fragments of elastic tissue, and other ECM components.

As the scar matures, there is progressive vascular regression, which eventually transforms the highly vascularized granulation tissue into a pale, largely avascular scar.

Many growth factors are involved in the above processes, including TGF- β , PDGF, and FGF as well as cytokines (IL-1 & TNF).

▪ **ECM and Tissue Remodeling**

The transition from granulation tissue to scar involves shifts in the composition of the ECM; even after its synthesis and deposition, scar ECM continues to be modified and remodeled.

The outcome of the repair process is, in part, a balance between ECM synthesis and degradation. The degradation of collagens and other ECM components is accomplished by a family of matrix metalloproteinases (MMPs), which are dependent on zinc ions for their activity.

MMPs include interstitial enzymes that degrade collagen, fibronectin, proteoglycans, & laminin.

MMPs are produced by a variety of cell types (fibroblasts, macrophages, neutrophils, synovial cells), and their synthesis and secretion are regulated by growth factors, cytokines, and other agents. Their synthesis may be suppressed pharmacologically with steroids.

CUTANEOUS WOUND HEALING

This is a process that involves both epithelial regeneration and the formation of connective tissue scar and is thus illustrative of the general principles that apply to wound healing in all tissues. The events are orchestrated by interplay of growth factors and ECM.

□ Cutaneous wound healing has three main phases:-

- **Inflammation.**
- **formation of granulation tissue.**
- **ECM deposition and remodeling .**

- ✓ Larger wounds also contract during the healing process.
- ✓ Events in wound healing overlap to a great extent and cannot be completely separated from each other.
- ✓ Based on the nature of the wound, the healing of cutaneous wounds can occur by first or second intention.

Healing by First Intention

One of the simplest examples of wound repair is the healing of a clean, uninfected surgical incision approximated by surgical sutures. This is referred to as primary union or healing by first intention.

The incision causes only focal disruption of epithelial basement membrane continuity and death of a relatively few epithelial and connective tissue cells. As a result, epithelial regeneration predominates over fibrosis. A small scar is formed, but there is minimal wound contraction.

The narrow incisional space first fills with fibrin-clotted blood.

✓ **Within 24 hours**, neutrophils are seen at the incision margin, migrating toward the fibrin clot.

- ✓ **Within 24 to 48 hours**, epithelial cells from both edges have begun to migrate and proliferate along the dermis. The cells meet in the midline beneath the surface scab, yielding a thin but continuous epithelial layer.
- ✓ **By day 3**, neutrophils have been largely replaced by macrophages, and granulation tissue progressively invades the incision space. Epithelial cell proliferation continues, yielding a thickened epidermal covering layer.
- ✓ **By day 5**, neovascularization reaches its peak as granulation tissue fills the incisional space.

The epidermis recovers its normal thickness as differentiation of surface cells yields a mature epidermal architecture with surface keratinization.

✓ **During the second week**, there is continued collagen accumulation and fibroblast proliferation that bridge the incision.

The leukocyte infiltrate, edema, and increased vascularity are diminished.

The long process of "blanching" begins, accomplished by increasing collagen deposition within the incisional scar and the regression of vascular channels.

✓ **By the end of the first month**, the scar comprises a cellular connective tissue largely devoid of inflammatory cells and covered by an essentially normal epidermis. The tensile strength of the wound increases with time.

However, the dermal appendages destroyed in the line of the incision are permanently lost.

Healing by Second Intention (healing by secondary union):-

When cell or tissue loss is more extensive, the repair process is more complex, the inflammatory reaction is more intense, there is abundant development of granulation tissue, and the wound contracts by the action of myofibroblasts.

This is followed by accumulation of ECM and formation of a large scar.

This mode of healing occurs in:-

- I. Large wounds.**
- II. Abscesses .**
- III. Ulcerations.**
- IV. After infarction in parenchymal organs.**

Secondary healing differs from primary healing in several respects:

- A larger clot or scab rich in fibrin and fibronectin forms at the surface of the wound.
- Inflammation is more intense because large tissue defects have a greater volume of necrotic debris, exudate, and fibrin that must be removed.

➤ Much larger amounts of granulation tissue are formed. A greater volume of granulation tissue generally results in a greater mass of scar tissue.

Secondary healing involves wound contraction.

Within 6 weeks, for example, large skin defects may be reduced to 5% to 10% of their original size, largely by contraction. This process has been ascribed to the presence of myofibroblasts, which are modified fibroblasts exhibiting many of the ultrastructural and functional features of contractile smooth muscle cells.

Wound healing

HEALING BY FIRST INTENTION

HEALING BY SECOND INTENTION

24 hours



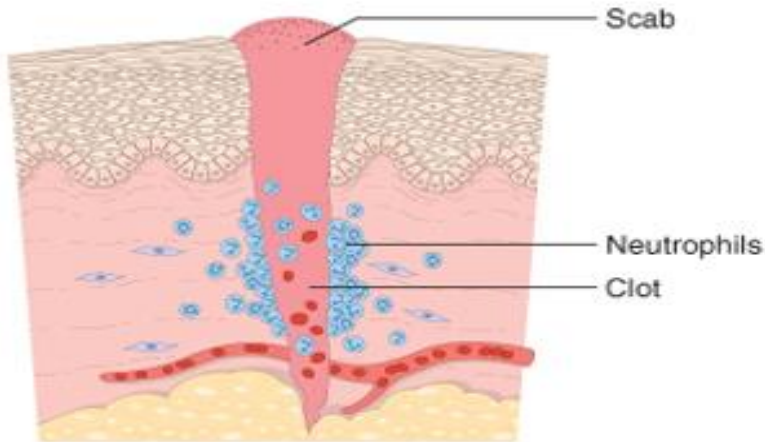

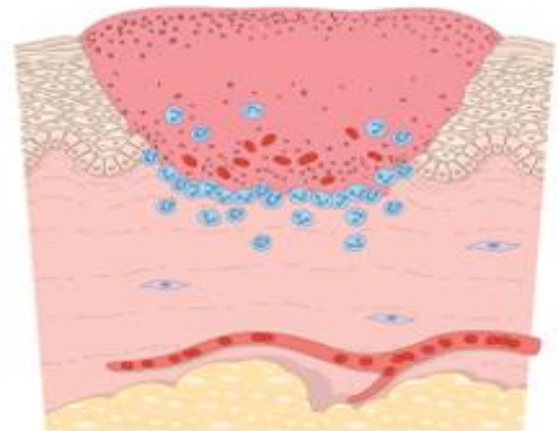

3 to 7 days



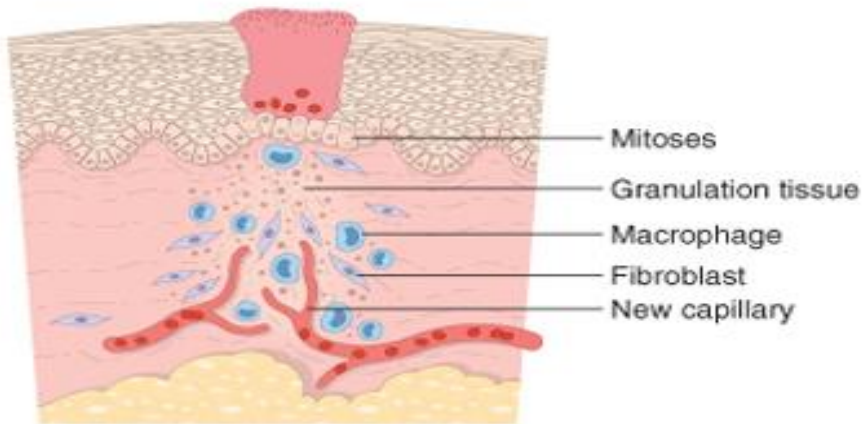

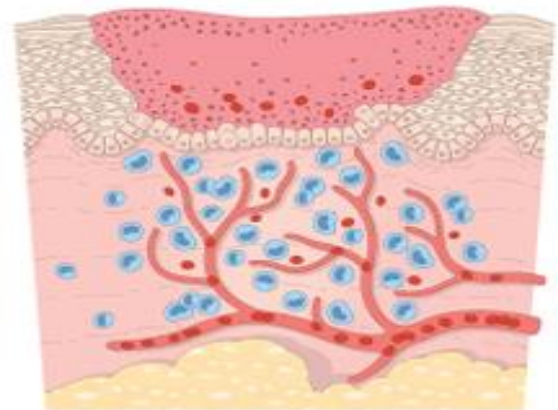

Weeks



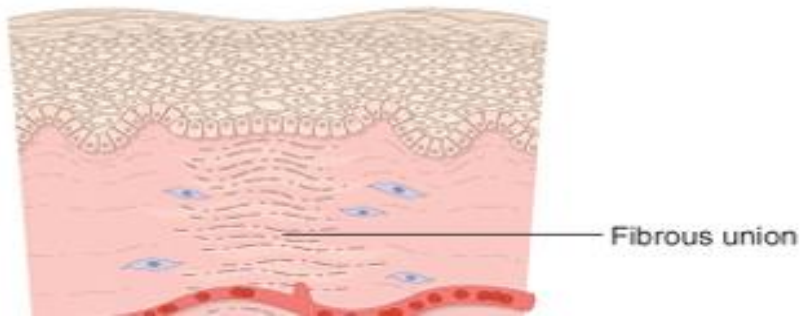

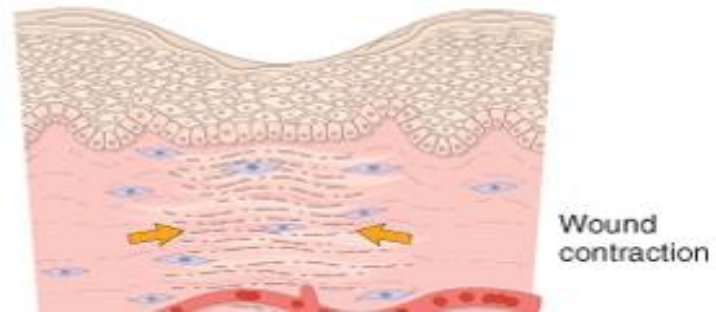

Wound Strength

Carefully sutured wounds have approximately 70% of the strength of unwounded skin, largely because of the placement of the sutures. When sutures are removed, usually at 1 week, wound strength is approximately 10% of that of unwounded skin, but this increases rapidly over the next 4 weeks.

The recovery of tensile strength results from collagen synthesis exceeding degradation during the first 2 months, and from structural modifications of collagen (e.g., cross-linking and increased fiber size) when synthesis declines at later times. Wound strength reaches approximately 70% to 80% of normal by 3 months but usually does not substantially improve beyond that point.

PATHOLOGIC ASPECTS OF REPAIR

Wound healing may be affected by several external or internal influences that reduce the quality or adequacy of the reparative process. Particularly important are infections and diabetes.

These adverse influences include:-

- 1. Infection** is the single most important cause of delay in healing; it prolongs the inflammation phase of the process and potentially increases the local tissue injury.
- 2. Nutrition** has profound effects on wound healing; protein deficiency & vitamin C deficiency, inhibits collagen synthesis and retards healing.

3. Glucocorticoids (steroids) have anti-inflammatory effects, and their administration may result in poor wound strength due to diminished fibrosis. In some instances, however, the anti-inflammatory effects of glucocorticoids are desirable. For example, in corneal infections, glucocorticoids are sometimes prescribed (along with antibiotics) to reduce the likelihood of opacity that may result from collagen deposition.

4. Mechanical variables such as increased local pressure or torsion may cause wounds to pull apart, or dehisce i.e. open out or gape.

5. Poor perfusion, due either to arteriosclerosis and diabetes or to obstructed venous drainage (e.g. in varicose veins), also impairs healing

6. Foreign bodies such as fragments of steel, glass, or even bone impede healing.

7. The type (and volume) of tissue injured is critical. Complete restoration can occur only in tissues composed of stable and labile cells; even then, extensive injury will probably result in incomplete tissue regeneration and at least partial loss of function.

Injury to tissues composed of permanent cells must inevitably result in scarring with, at most, attempts at functional compensation by the remaining viable elements. Such is the case with healing of a myocardial infarct.

8. The location of the injury and the character of the tissue in which the injury occurs are also important. For example, inflammation arising in tissue spaces (e.g., pleural, peritoneal, synovial cavities) develops extensive exudates. Subsequent repair may occur by digestion of the exudate, initiated by the proteolytic enzymes of leukocytes and resorption of the liquefied exudate.

This is called resolution, and in the absence of cellular necrosis, normal tissue architecture is generally restored. However, in the setting of larger accumulations, the exudate undergoes organization: granulation tissue grows into the exudate, and a fibrous scar ultimately forms.

Aberrations of cell growth and ECM production

This may occur even in what begins as normal wound healing.

1. **Keloid** refers to the accumulation of exuberant amounts of collagen that give rise to prominent, raised scars. There appears to be a heritable predisposition to keloid formation, and the condition is more common in blacks.

Keloid



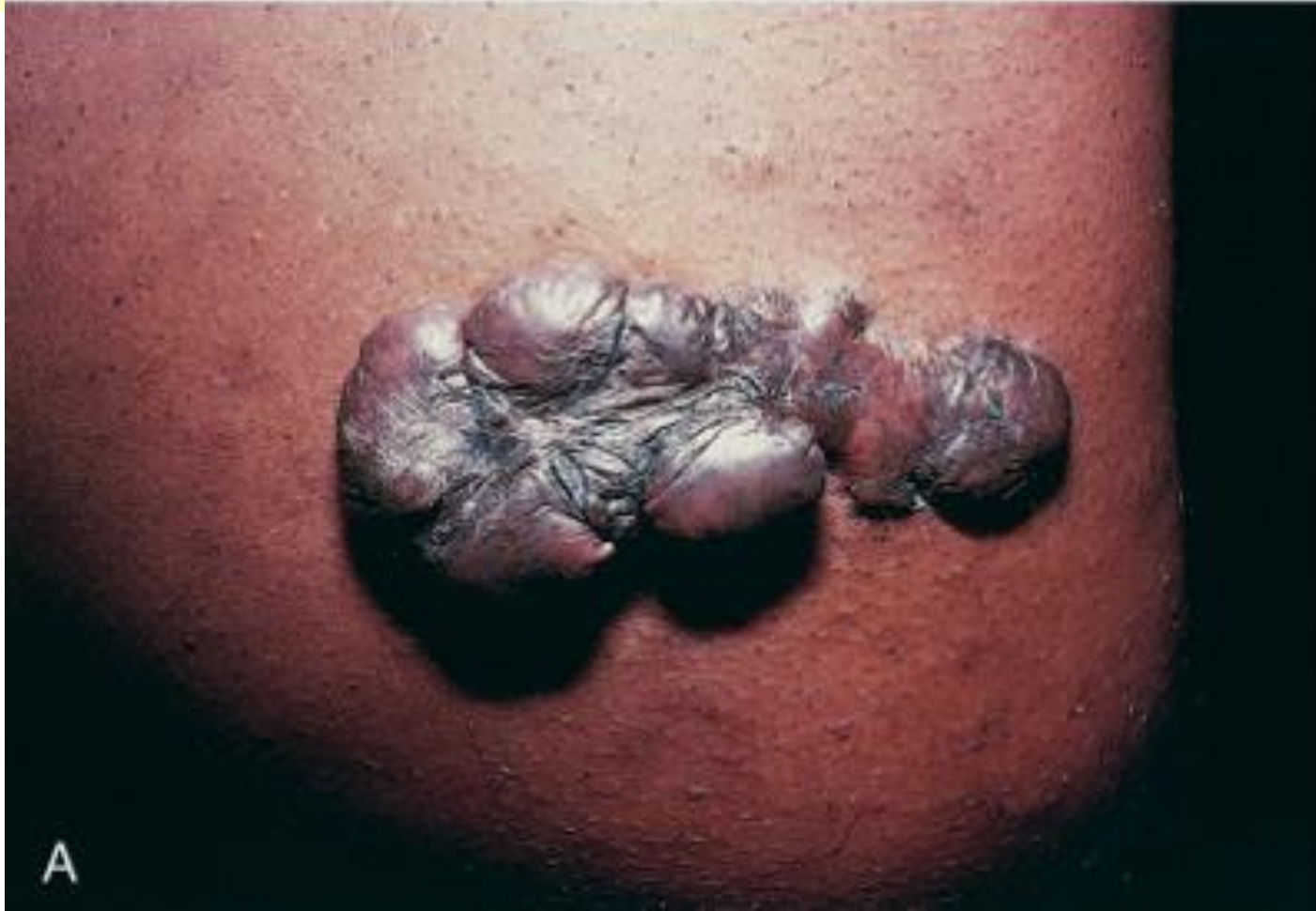

Excess collagen deposition in the skin forming a raised scar known as a keloid.

2. Exuberant granulation: healing wounds may also generate excessive granulation tissue that protrudes above the level of the surrounding skin and hinders re-epithelialization. The restoration of epithelial continuity requires cautery or surgical resection of the granulation tissue.

3. Disabling fibrosis associated with chronic inflammatory diseases such as rheumatoid arthritis, pulmonary fibrosis, and cirrhosis have many similarities to those involved in normal wound healing. In these diseases, however, persistent stimulation of fibrogenesis results from chronic immune reactions that sustain the synthesis and secretion of growth factors, fibrogenic cytokines, and proteases.

Collagen degradation by collagenases, normally important in wound remodeling, is responsible for much of the joint destruction seen in rheumatoid arthritis.

Rheumatoid arthritis



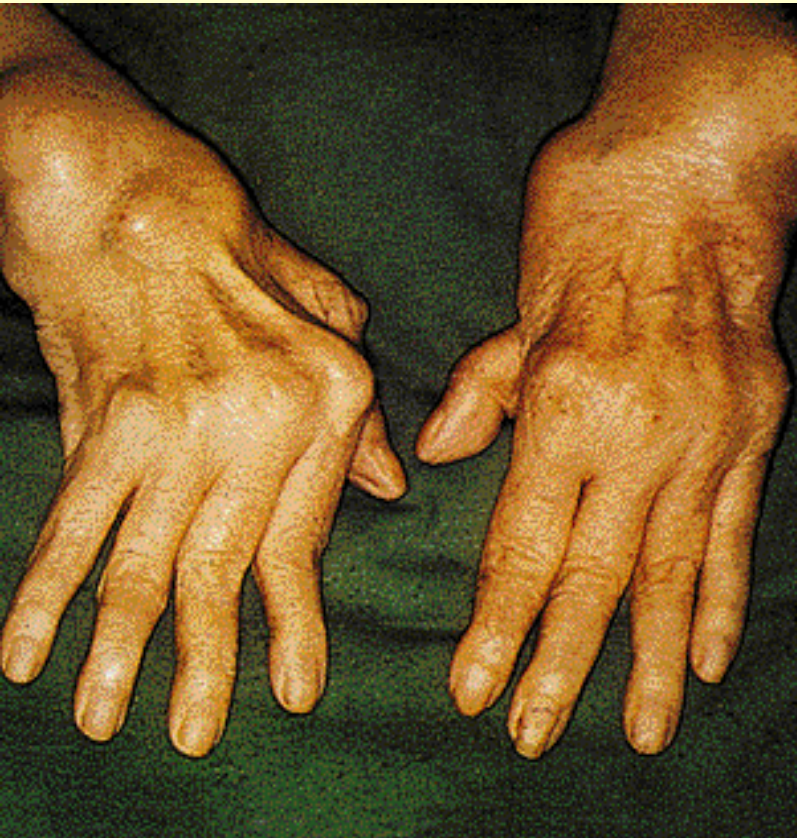

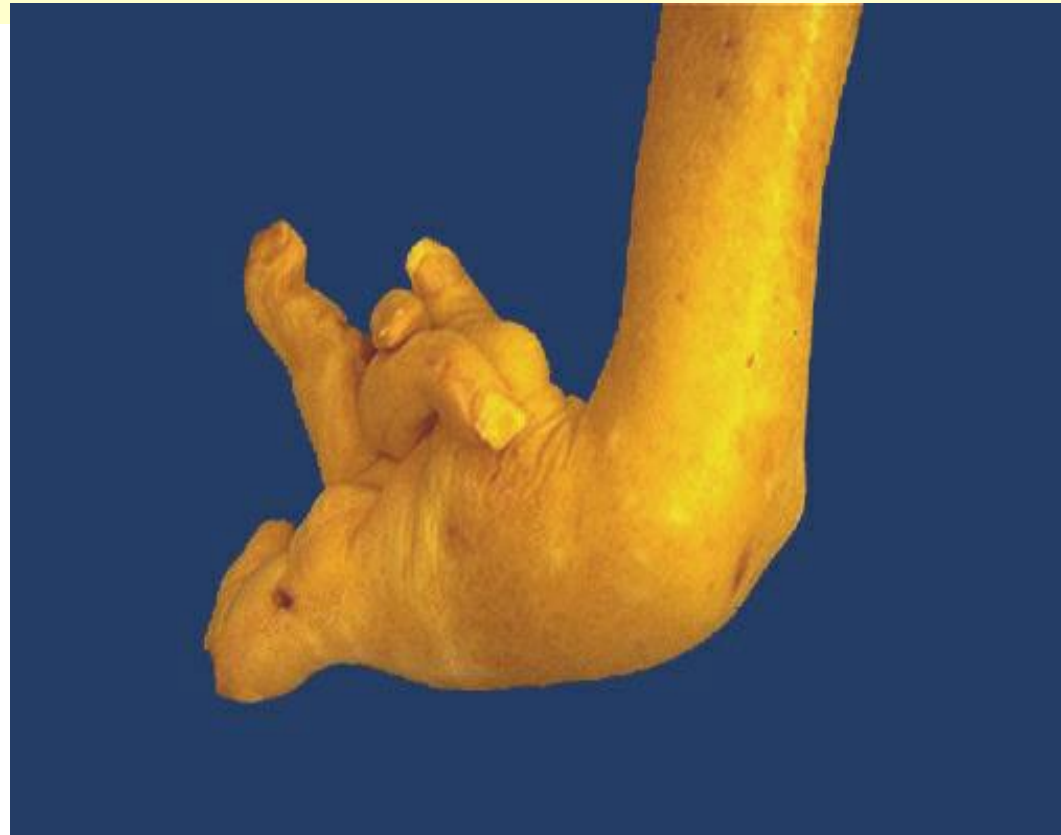

This deformity of the hand is due to rheumatoid arthritis (RA). This autoimmune disease leads to synovial proliferation and joint destruction, typically in a symmetrical pattern involving small joints of hands and feet, followed by wrists, ankles, elbows, and knees. Rheumatoid factor can be identified serologically in most, but not all, RA patients.