

STRIDOR

Stridor is a continuous inspiratory harsh sound produced by partial obstruction in the region of the larynx or trachea. Total obstruction → cyanosis & death.

Etiology

Acute stridor

Infectious croup

1. Acute viral laryngitis
2. Spasmodic laryngitis
3. Laryngotracheobronchitis
4. Acute bacterial tracheitis
5. Acute bacteria epiglottitis

Other causes

1. Laryngeal diphtheria
2. Laryngeal foreign body
3. Laryngospasm
4. Laryngeal edema (allergy, post-extubation)
5. Laryngeal compression (acute)

Chronic stridor

Congenital chronic stridor

1. Laryngomalacia (most common)
2. Tracheomalacia
3. Laryngeal web
4. Laryngeal tumors or cyst
5. Laryngeal compression (congenital)

Acquired chronic stridor

1. Laryngeal stenosis
2. Tracheal stenosis
3. Laryngeal tumors
4. Laryngeal paralysis
5. Laryngeal compression (acquired)

Clinical grades of stridor

Grade 1 (Exertional stridor) : Stridor appears during crying or exercise.

Grade 2 (Continuous stridor or stridor at rest) : Stridor is present at rest & become worse with exertion. Infants < 1 yr of age should be hospitalized.

Grade 3 (Stridor with retractions) : Stridor is continuous & accompanied with suprasternal & supraclavicular retractions. The patient looks anxious, irritable, & struggling for breathing. Hospitalization is indicated for all cases.

Grade 4 (Stridor with cyanosis) : In addition to continuous stridor & retractions, cyanosis & altered consciousness occur denoting severe respiratory failure. Urgent hospitalization & ET intubation are indicated.

Acute stridor

The onset is abrupt or acute & the duration of the illness is short (<1 wk). It is much more common & life-threatening than chronic type. Most cases of acute stridor are caused by common viral or bacterial infections of the larynx or the trachea (infectious croup). However, other causes should be in mind & should be routinely excluded.

Infectious croup

It includes 5 clinical entities with increasing severity (3 viral & 2 bacterial). Viral infections are more common & are usually milder than bacterial infections. Parainfluenza viruses are the principal agents but other viruses may be responsible as influenza viruses, adenoviruses, & RSV. With bacterial infections, fever is high & airway obstruction is severe. Staphylococcus aureus (acute tracheitis) & hemophilus influenza type b (acute epiglottitis) are the 2 main causative bacteria.

1. Acute viral laryngitis :

It is a common viral infection which occur mainly in children aging 1-3 yrs. The illness starts with mild fever, rhinitis, & croupy cough. Stridor appears 1-2 days later & it is usually mild to moderate. Symptoms usually subsides over few or several days.

2. Spasmodic laryngitis :

It is a viral or probably allergic laryngitis which is characterized by an attack of croupy cough & stridor that occur principally at night. Stridor is usually moderate in severity & only lasts for several hours. The attack may be repeated at nights of the 2nd & 3rd days but it is usually milder. Recurrence may occur.

3. Laryngotracheobronchitis (croup) :

It is a common potentially serious viral infection which mainly occurs in children < 3 yrs of age. The illness starts with mild to moderate fever, rhinitis, barking cough, & hoarseness. Stridor appears 1-2 days later & it is usually moderate to severe inspiratory one. Symptoms are characteristically worse at night & often recur with decreasing intensity for several days & resolve completely within a week. Agitation & crying greatly aggravate the illness. Chest examination reveals slightly ↑RR. There may be ↓air entry, prolonged expiration, & expiratory rhonchi. Rarely, the URT obstruction progresses →↑RR, nasal flaring, suprasternal, infrasternal, & intercostals retractions associated with continuous stridor. Croup is a clinical diagnosis & does not require a radiograph of the neck which may show the typical subglottic narrowing (steeple sign). Radiograph should be considered only after airway stabilization in children who have atypical presentations & it may be helpful in distinguishing between severe laryngotracheobronchitis & epiglottitis in which the lateral neck X- rays reveals the "thumb sign" due to swollen epiglottis.

Steeple sign



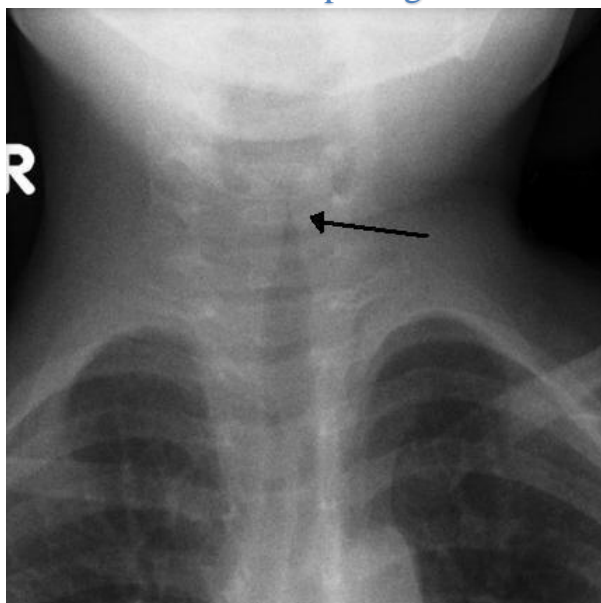

Thumb sign



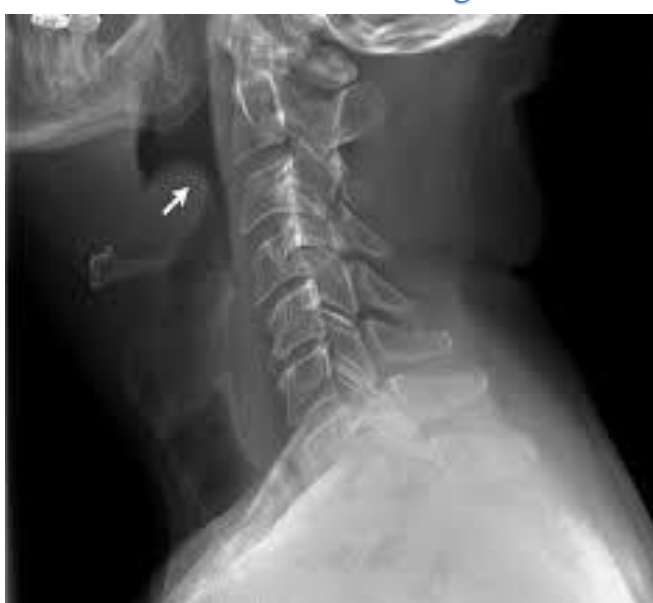

4. Acute bacterial tracheitis :

It is a serious bacterial infection mainly caused by staphylococcus aureus & principally occurs in children < 3 yrs of age. The illness starts with high fever & gradually progressive stridor. Airway obstruction becomes severe & the illness simulates epiglottitis but direct laryngoscopy reveals normal epiglottis. Polymorphnuclear leukocytosis is usually present.

5. Acute bacterial epiglottitis :

It is a very serious & life-threatening infection mainly caused by hemophilus influenzae type b bacteria. It has become a rare disease due to immunization. It principally occurs in children > 3 yrs of age (3-7 yrs). The illness starts abruptly with high fever & rapidly progressive stridor. Airway obstruction becomes severe within hours. Cyanosis & death rapidly occurs if urgent ET intubation is delayed. Other signs are drooling of mouth (due to inability to swallow) & laboured breathing. The child is

leaning forward with open mouth. The barking cough is rare. Treatment consists of ET-intubation for 2-3 days or tracheostomy followed by IV antibiotics.

Management

Home management

- 1.** Most afebrile patients with mild infectious laryngitis, mild laryngotracheobronchitis, or spasmodic laryngitis can be managed at home.
- 2.** Warm & moist environment : by taking the child into a bathroom & turning on the hot shower or hot taps. Inhalation of the hot steam will usually relieve minor obstruction within 30-60 minutes.
- 3.** Drug therapy: Antibiotics (as amoxicillin) & steroids (as dexamethasone) may be used especially in borderline moderate cases to ↓need for hospitalization. Expectorants or mucolytics may be used in croup.

Hospital management

Hospitalization

Is indicated in the following condition:

- 1.** Any infant with grade 2 stridor
- 2.** Any child with grade 3 stridor
- 3.** Suspected bacterial disease (high fever & severe obstruction)
- 4.** Grade 4 stridor is an indication of immediate hospitalization & ET- intubation.

Close observation :

Frequent monitoring of HR, RR, degree of retractions, colour, & level of consciousness is very essential to assess the course of the illness & to identify those in need for ET-intubation.

Minimal disturbances :

Nursing & medical procedures which disturb the child or ↑anxiety should be minimized. The mother should remain beside the child for reassurance, at least until he sleeps.

Humidification :

Warm & moist atmosphere is generally useful. Inhalation of warm water vapor may be helpful in relieving the laryngeal obstruction. This cool mist can be given by nebulizer (cold steam nebulizer). The proposed mechanisms of this cool mist are that it : 1. moistens airways secretions to facilitate clearance 2. Soothes inflamed mucosa & 3. provides comfort & reassurance to the child, & ↓anxiety.

Drug therapy :

It may include:

1. Nebulized epinephrine :

This →marked ↓in the need for tracheostomy in croup. The mechanism of action may be the constriction

Of the precapillary arterioles through the α - adrenergic receptors →fluid resorption from the interstitial space

& a ↓in the laryngeal mucousa edema. It is indicated in :

1. Moderate-severe stridor at rest.
2. The need for intubation.
3. Respiratory distress.
4. Hypoxia.

When stridor does not respond to cool mist. It should be used cautiously in patients with tachycardia, heart conditions as TOF, & ventricular outlet obstruction because of the possible side effects.

2. Corticosteroids :

It is the most commonly used & the most essential therapy in croup. This →↓edema in the laryngeal

Mucosa through their anti-inflammatory action. A single IM dose of dexamethasone 0.6 mg/kg (sometimes, a dose as low as 0.15 mg/kg may be effective). Oral dexamethasone is also effective. Oral prednisolone 1-2mg/kg may be used.

3. Antibiotics:

They are not indicated in croup (viral) but parenteral antibiotic therapy is important when a bacterial infection is suspected especially in those with high fever. The choices are : Ceftriaxone 50 mg/kg/day single dose (or 100 mg/kg/day in 2 divided doses) or a combination of Ampicillin+Sulbactam.

4. Sedatives are contraindicated because they impair consciousness.

5. Preliminary studies with Helium-O2 mixture (Heliox) have shown similar clinical improvement in children with croup.

O2 therapy :

Although it is important to relieve hypoxia, this has 2 disadvantages : 1st,it delays the appearance of cyanosis which is an important indication for mechanical ventilation, 2nd, it is usually rejected by the child & makes him more upset. However,O2 can be used if the patient tolerates it & if the observation is to close.

Feeding :

Maintenance IV fluid is usually needed during the 1st 24 hrs. Careful oral intake is usually initiated from the 2nd day.

Mechanical relief of obstruction :

Fortunately, 98% of cases improve within 48 hrs with the previous measures. In 2% of cases, ET-intubation (or tracheostomy) is necessary to relieve the severe obstruction. The main indications are : cyanosis, altered consciousness extreme restlessness, or gradual progression of the degree of the airway obstruction.

Patients may be safely discharged home after 2-3 hrs period of observation provided there are no stridor at rest, normal air entry, normal color, normal level of consciousness, & given steroids.

Prognosis

1. The outcome of acute laryngotracheobronchitis, laryngitis, & spasmodic laryngitis is excellent.
2. Most deaths from croup are caused by laryngeal obstruction or due to complications of tracheostomy.
3. Untreated epiglottitis has a mortality rate of 6% in some series (bad prognosis), but if the diagnosis is made & appropriate treatment is initiated at a proper time → better prognosis.