

Maxillary Right First Molar

By:

Dr. Mohanad Azzawi

<https://www.youtube.com/watch?v=eI0zfGFXqM0>





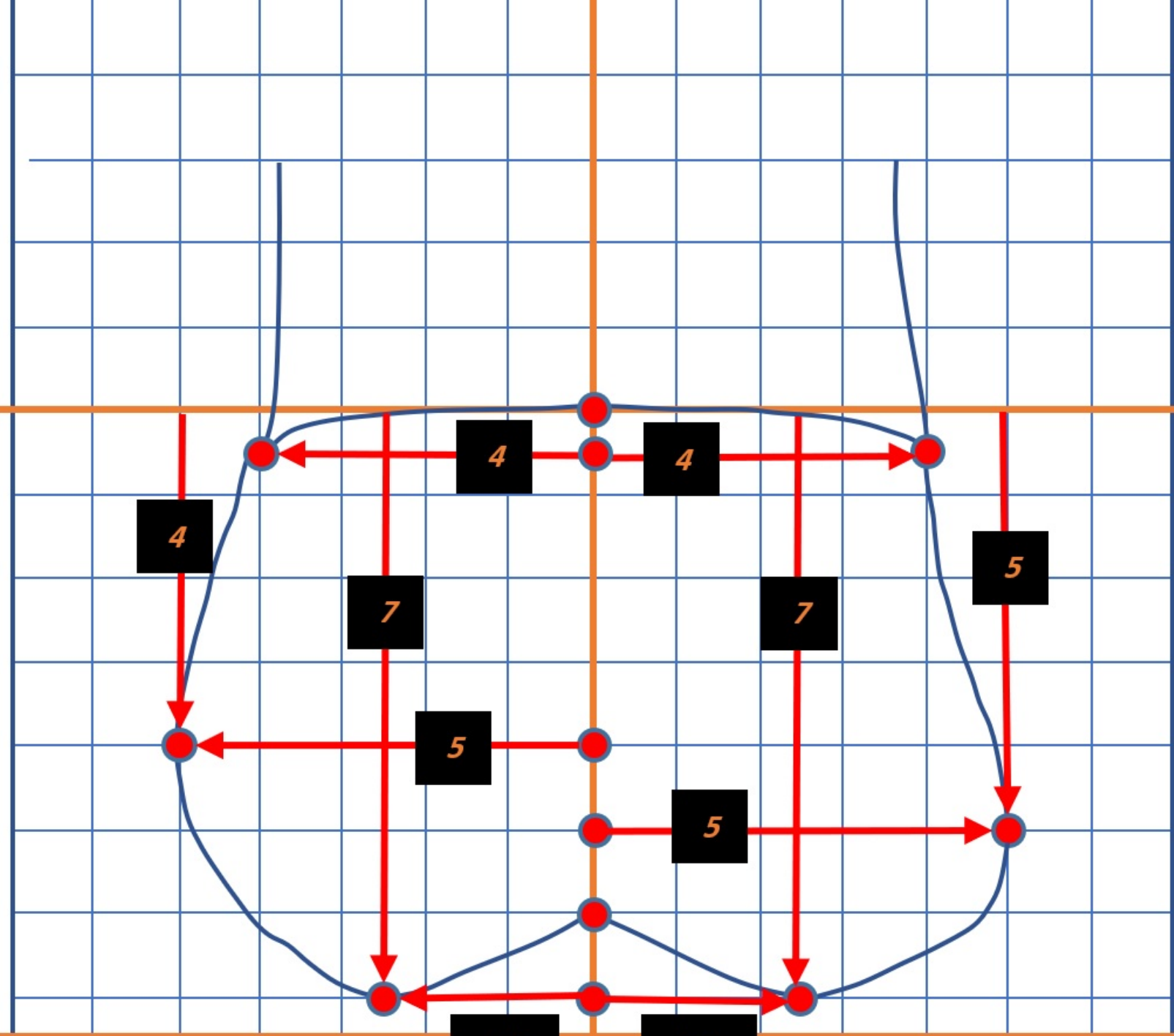

Buccal Aspect



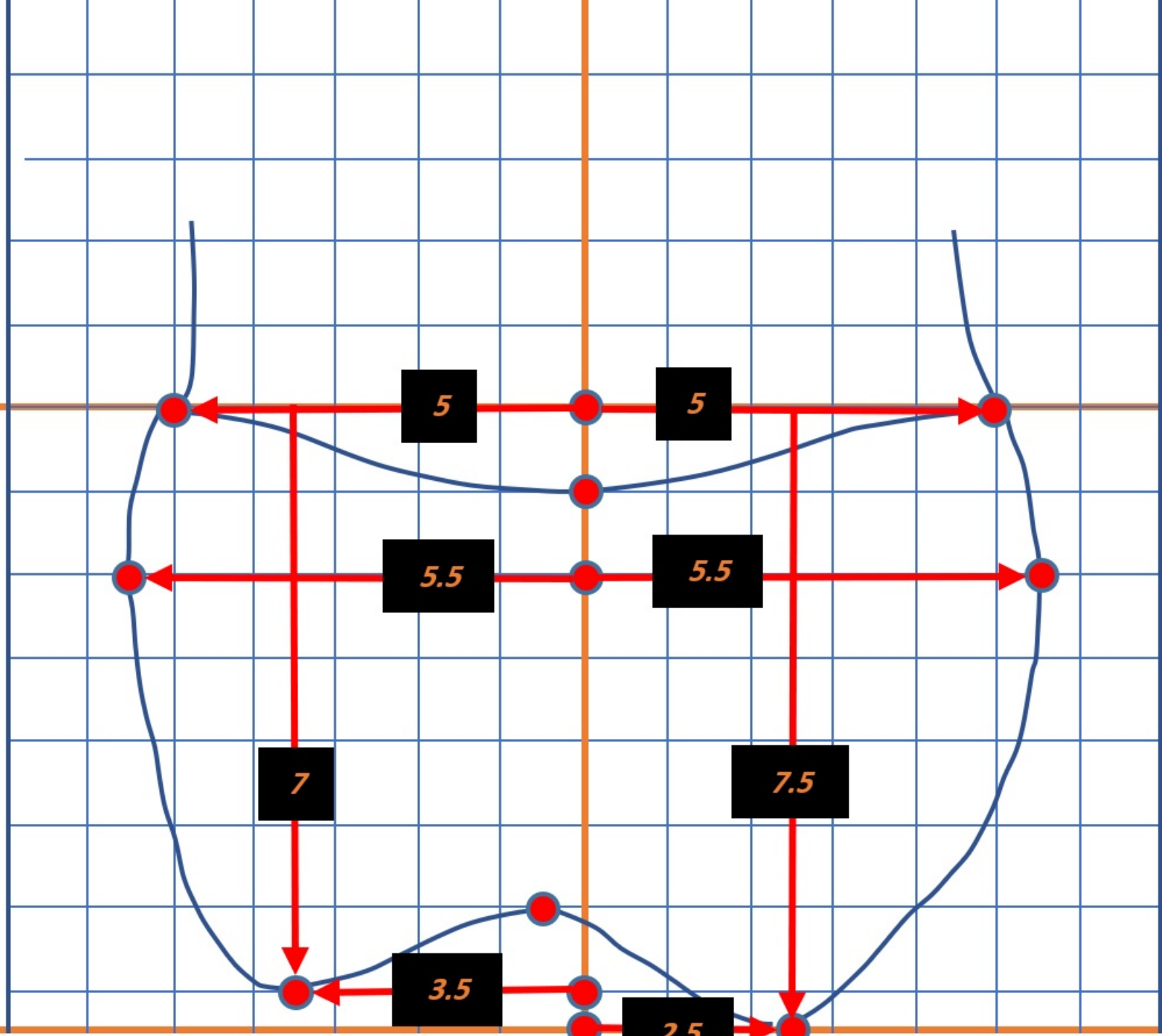

Mesial Aspect

